



# Alcoolisation de la veine de Marshall

Partage d'expérience

Dr Alexandre ZHAO - Service de rythmologie - CMC Ambroise Paré



AG ou Sédation?

En rythme sinusal ou en  
tachycardie?



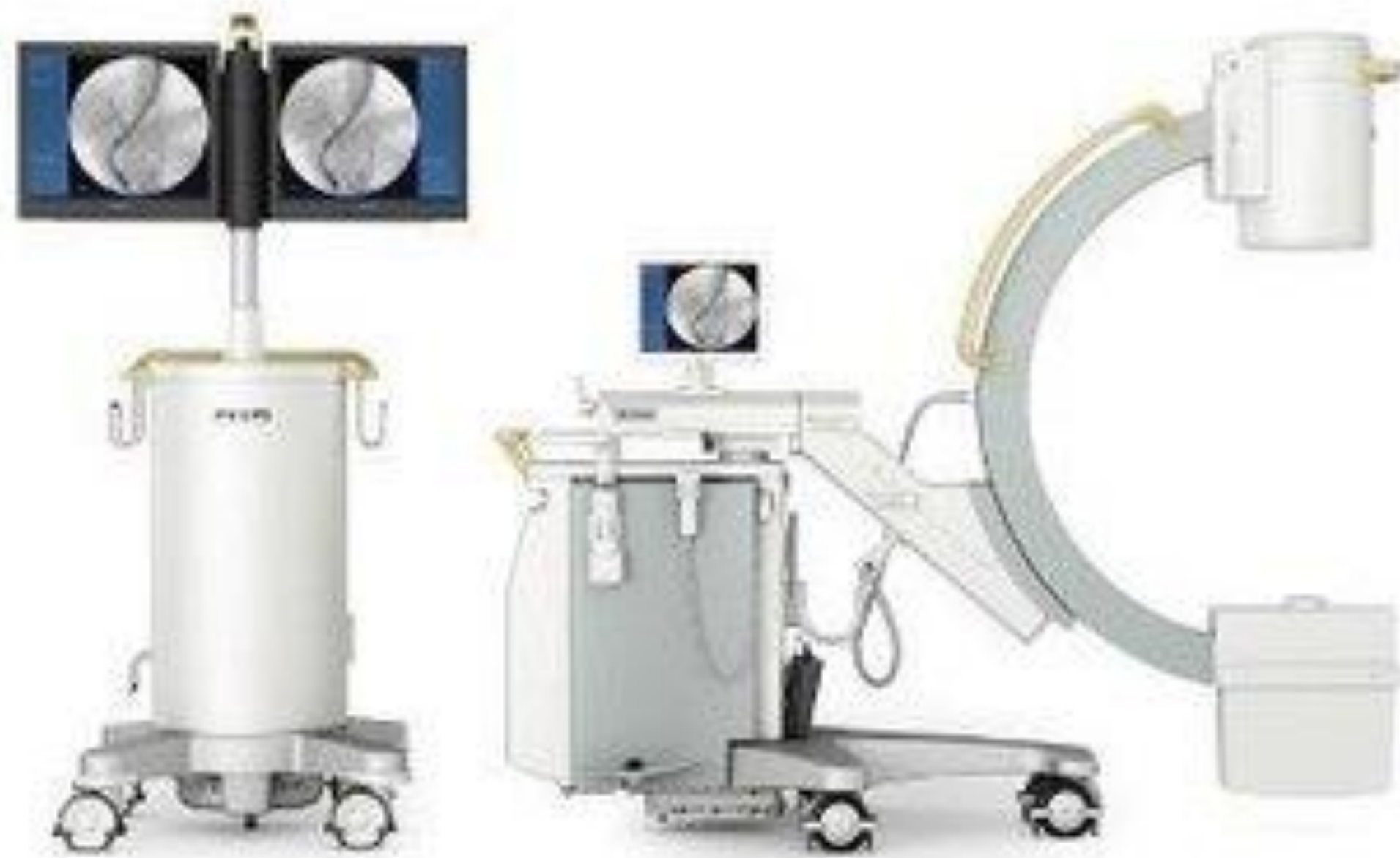

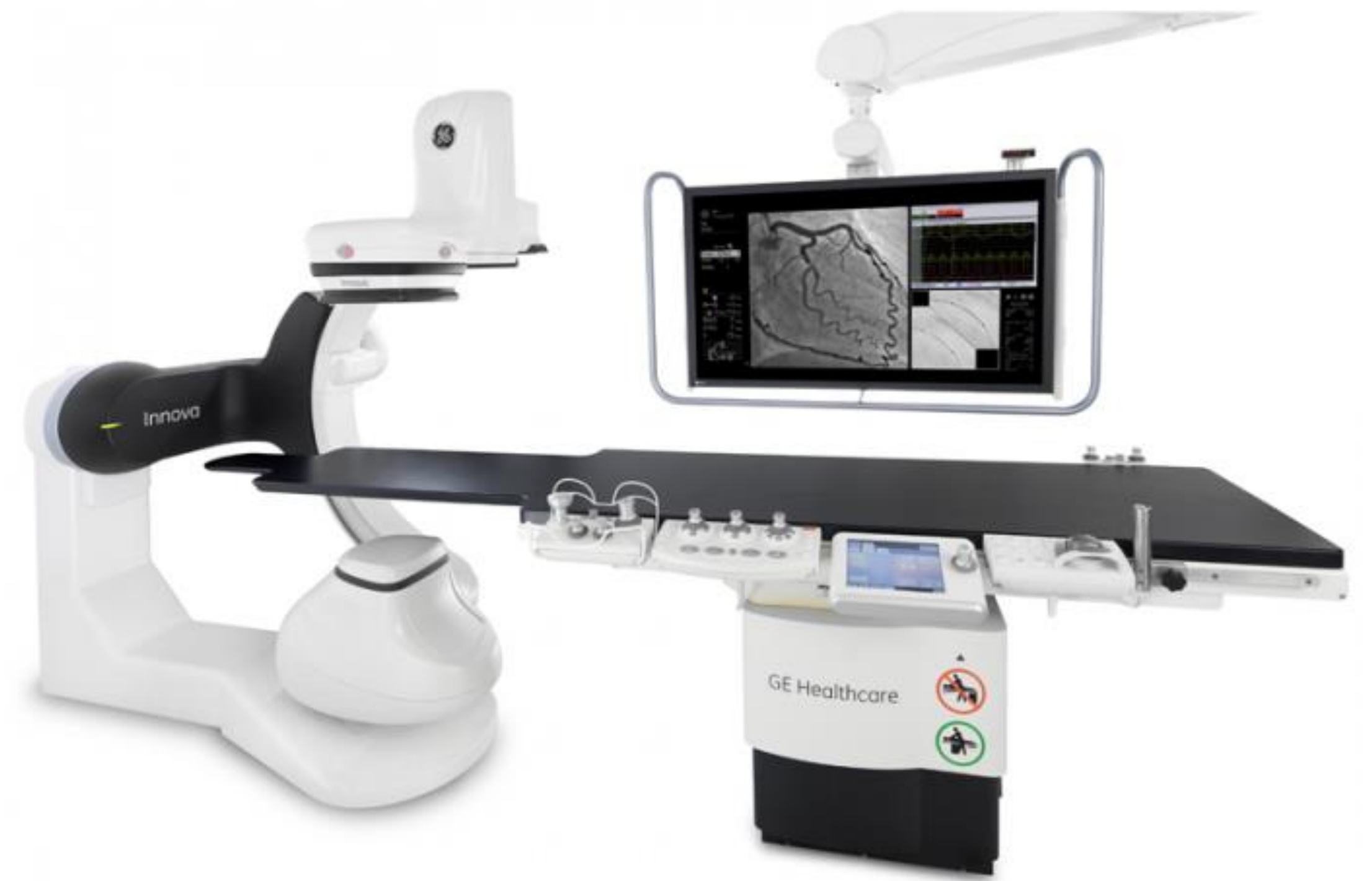

Cathétériser le SC

### D Curve

(Blue / 6.4 cm)



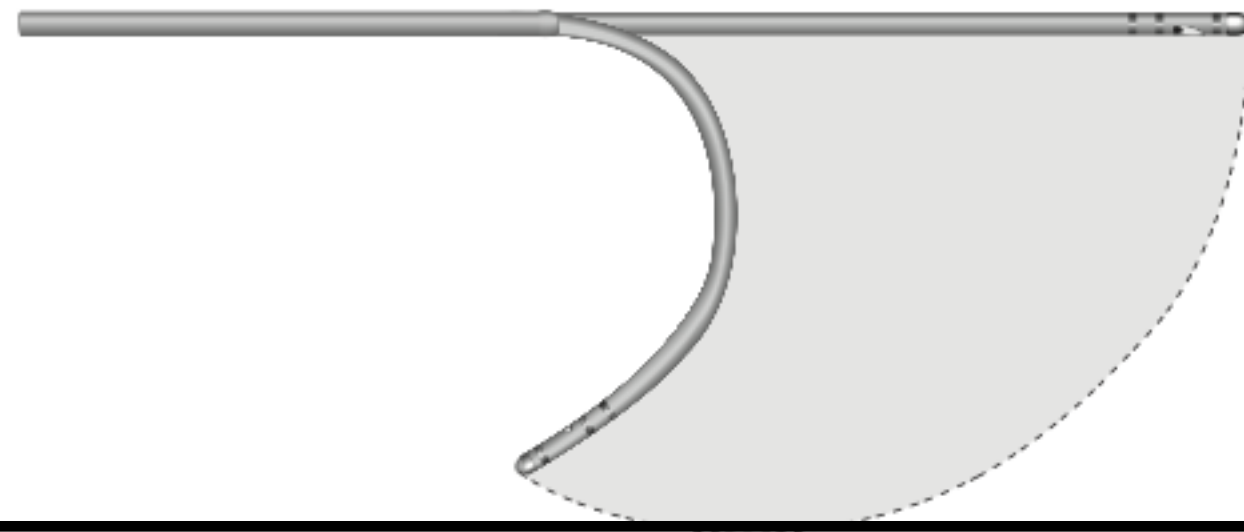

### F Curve

(Orange / 7.6 cm)



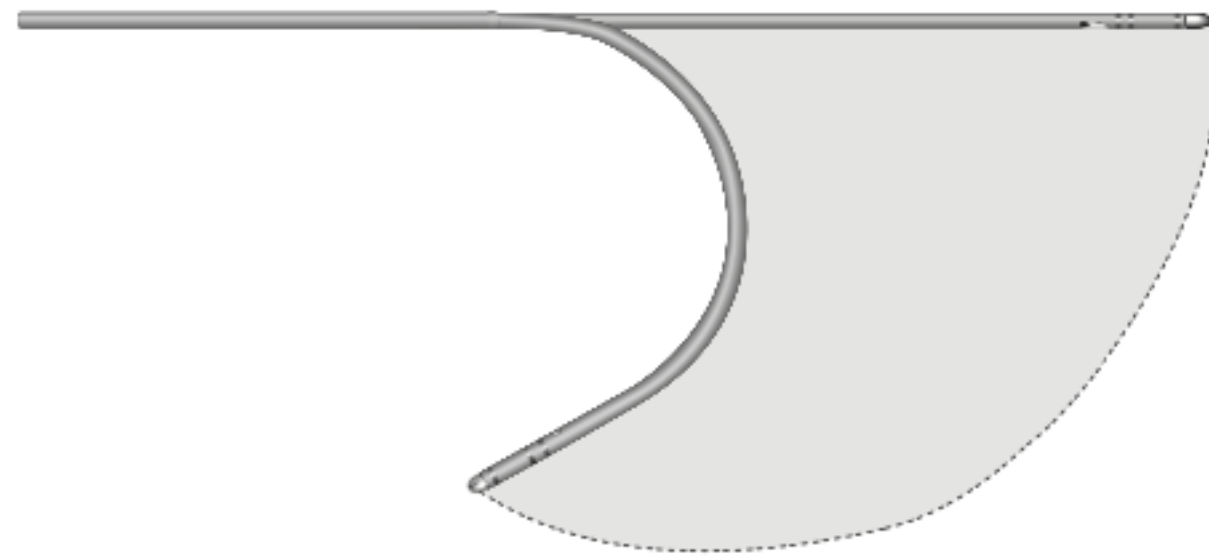

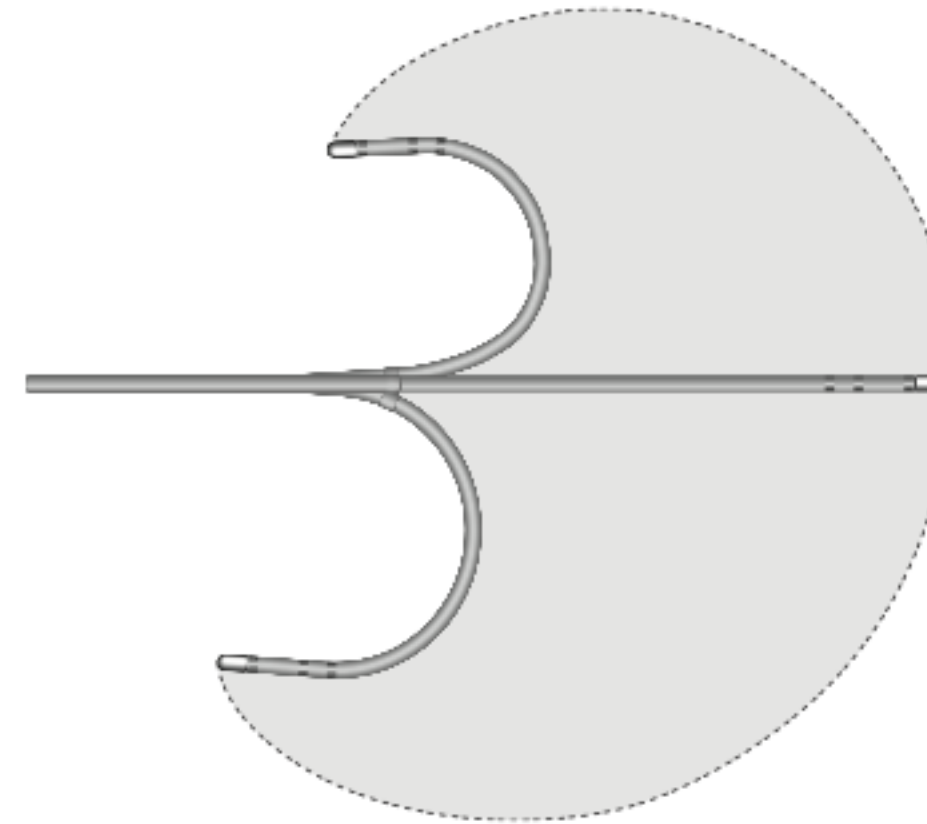

### D-F Curve

(Blue / Orange)



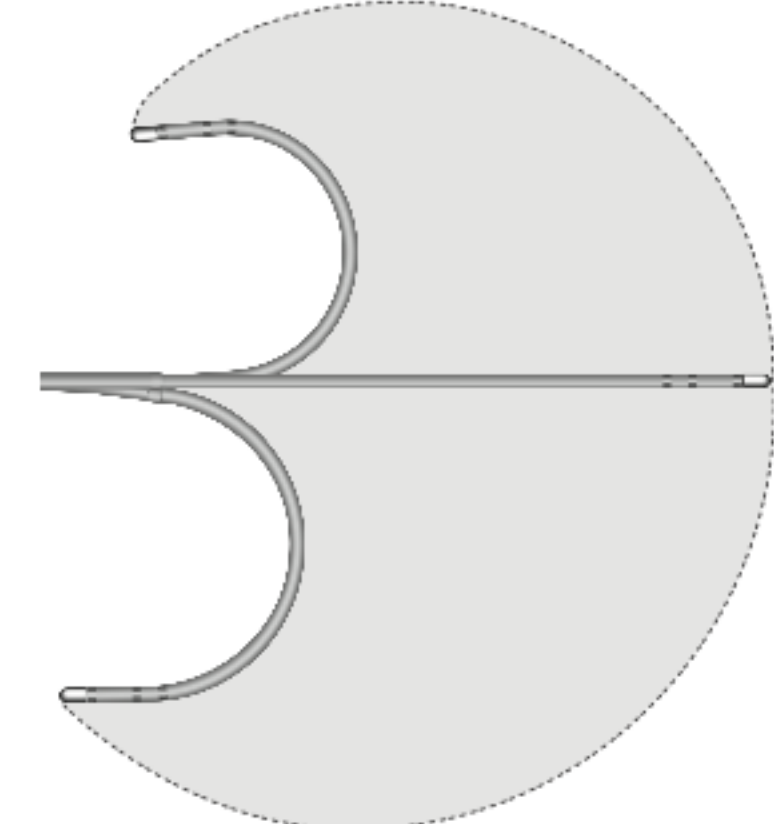

### F-J Curve

(Orange / Black)



# Abbott

Gaine transeptale **TorFlex<sup>MC</sup>**

## CARDIAGUIDE<sup>TM</sup>

Fixed Sheath



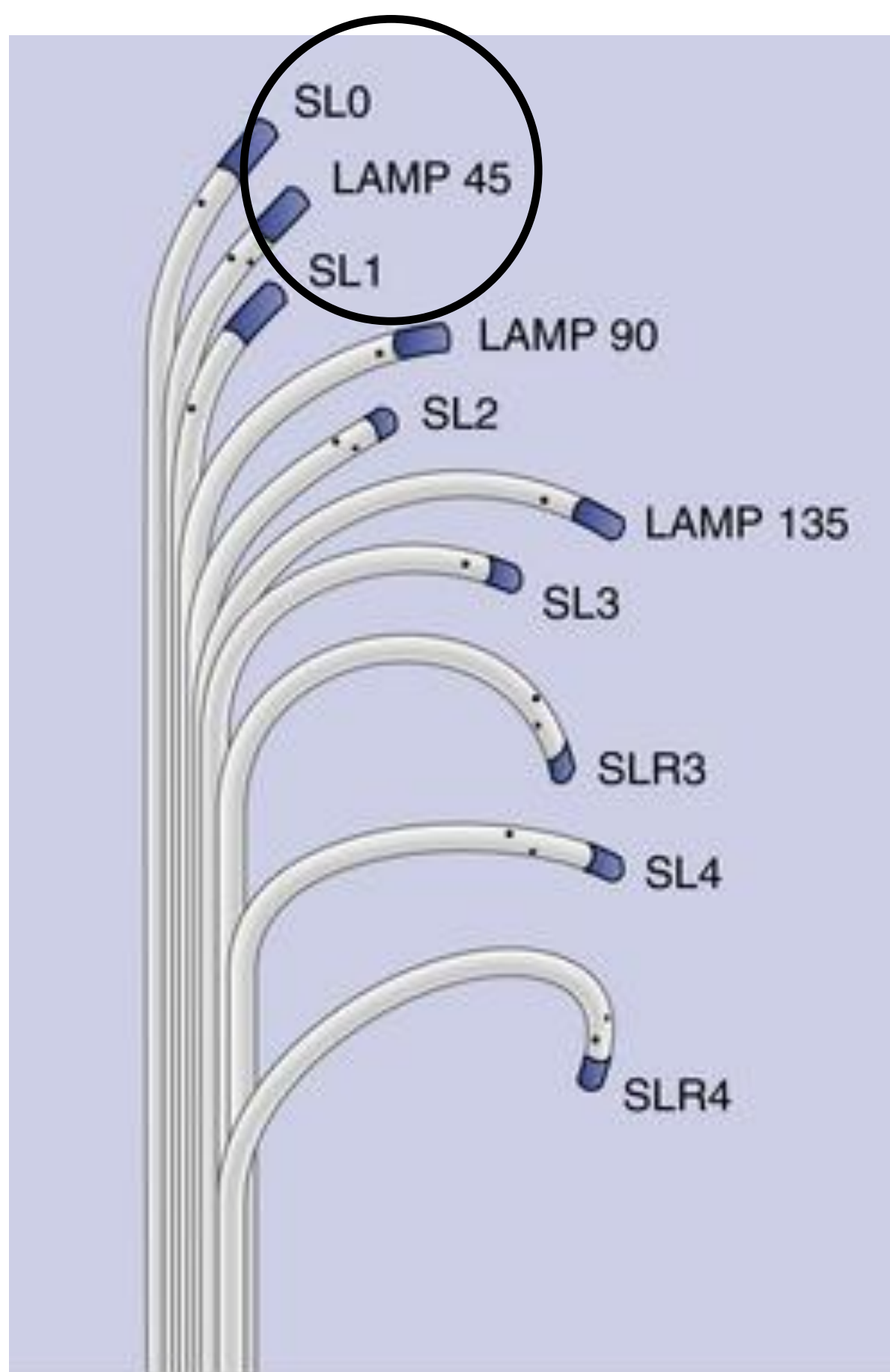

### COURBES

Courbe prononcée



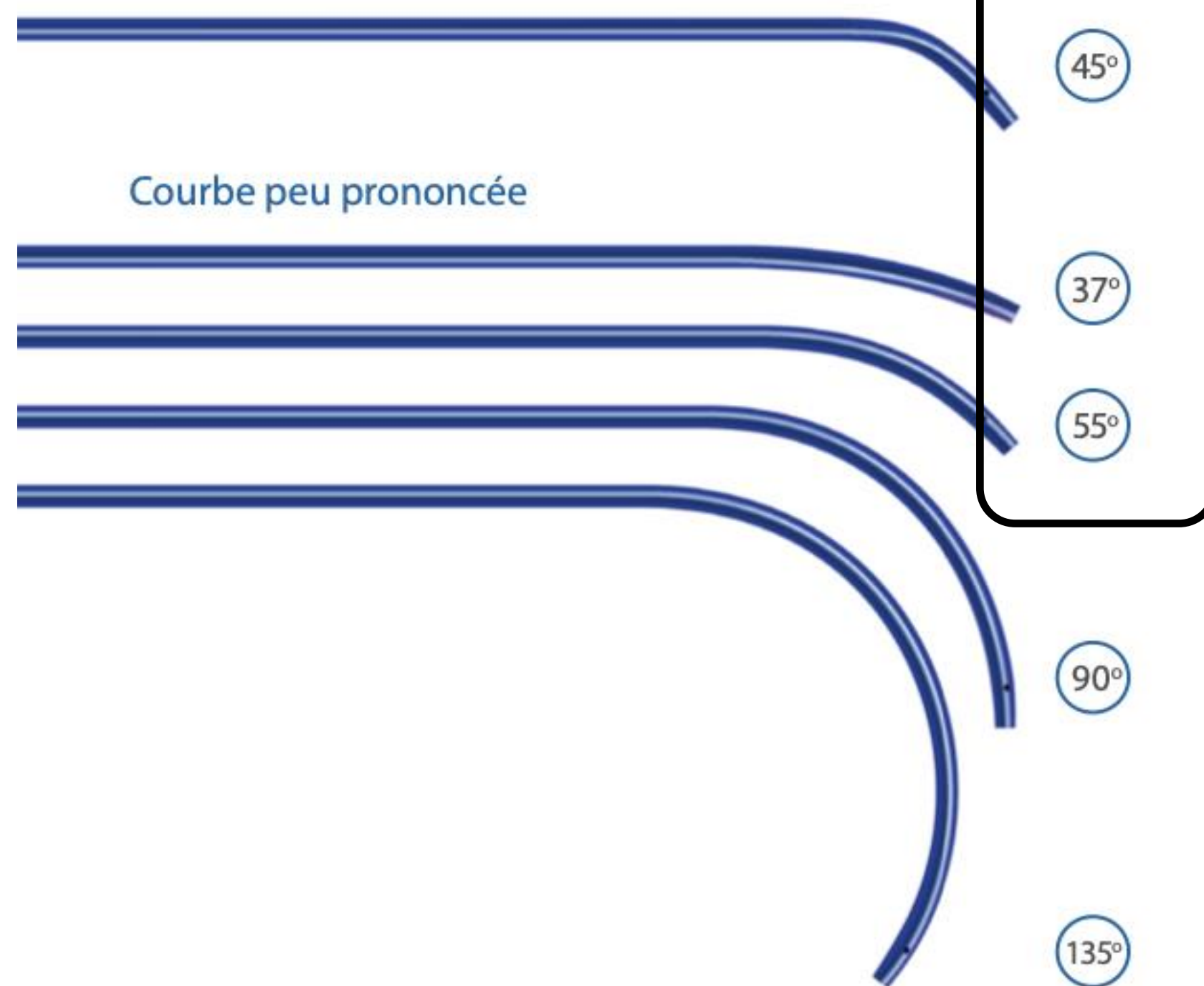

# AGILIS NXT

STEERABLE INTRODUCER



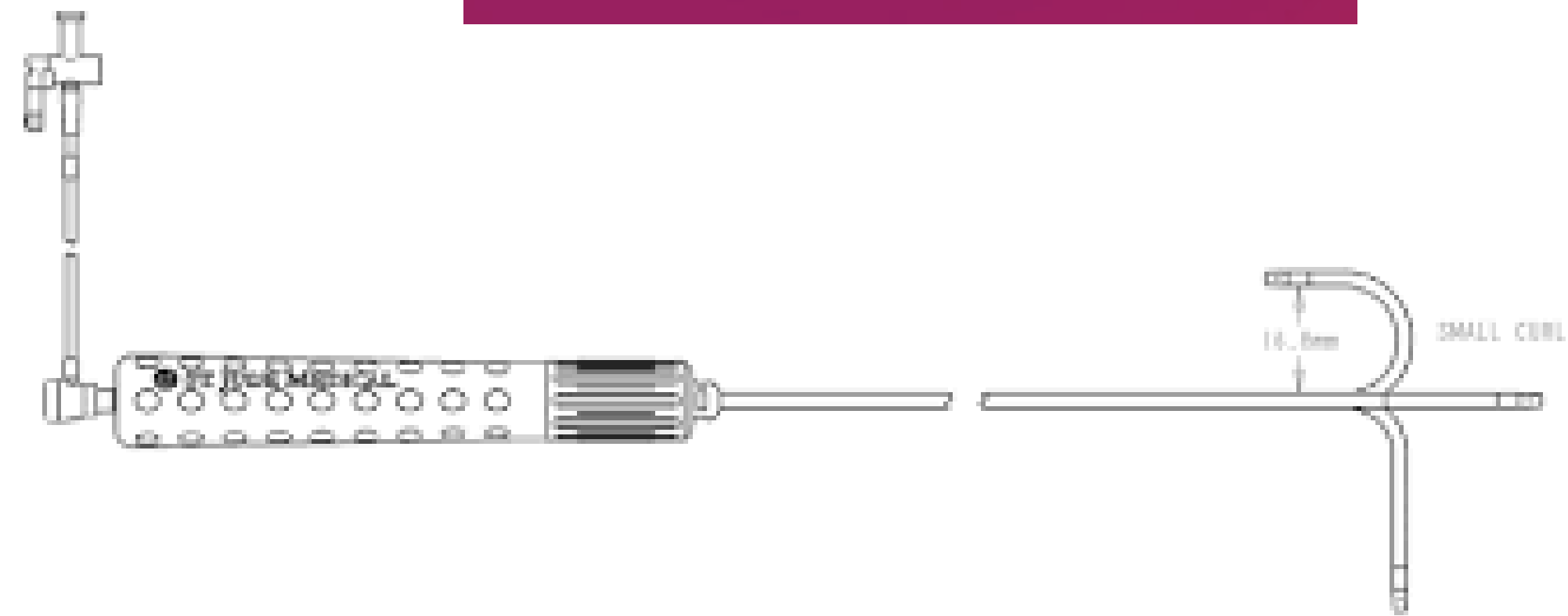

CARTO  
**VIZIGO™**  
Bi-Directional Guiding Sheath

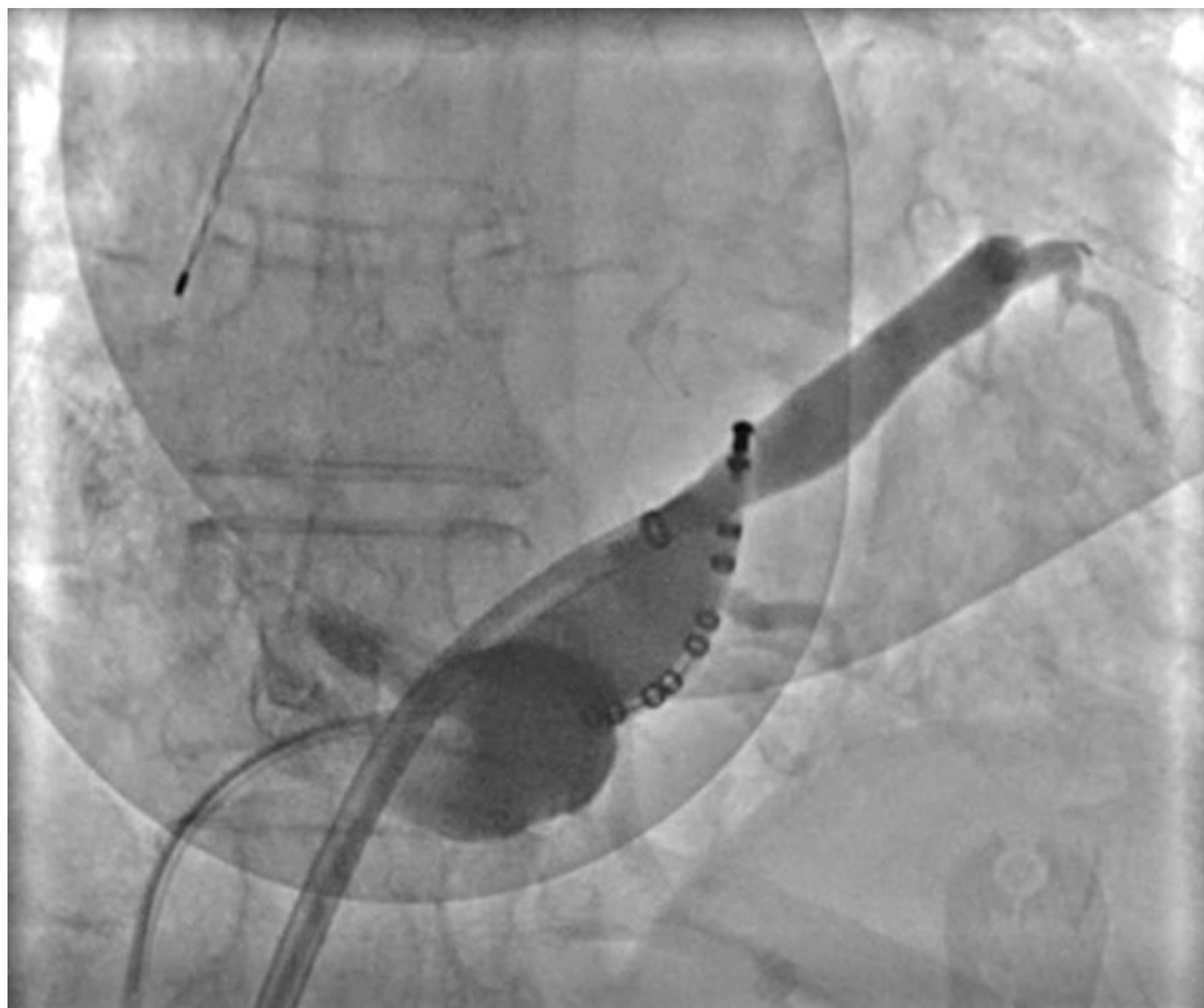

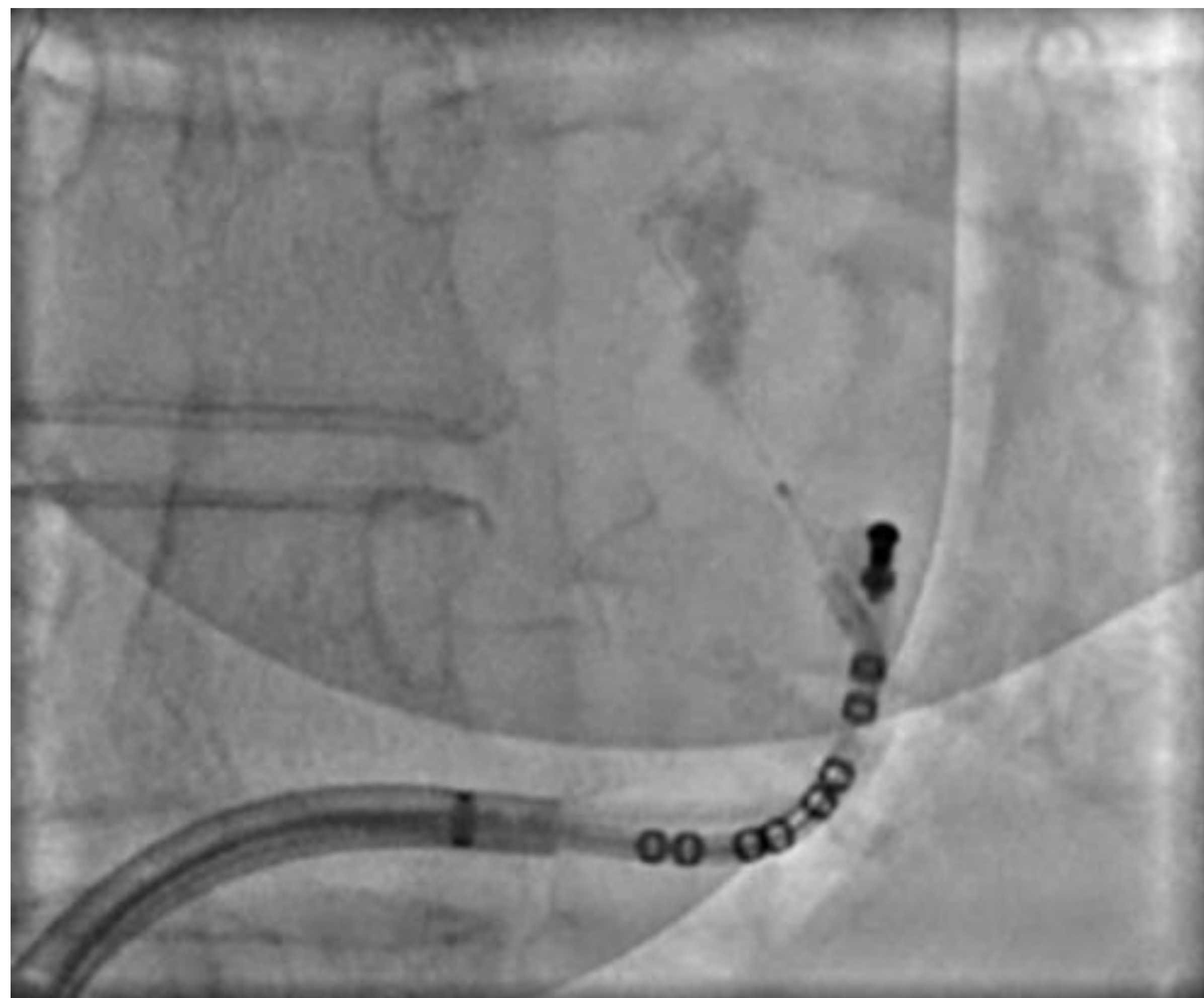

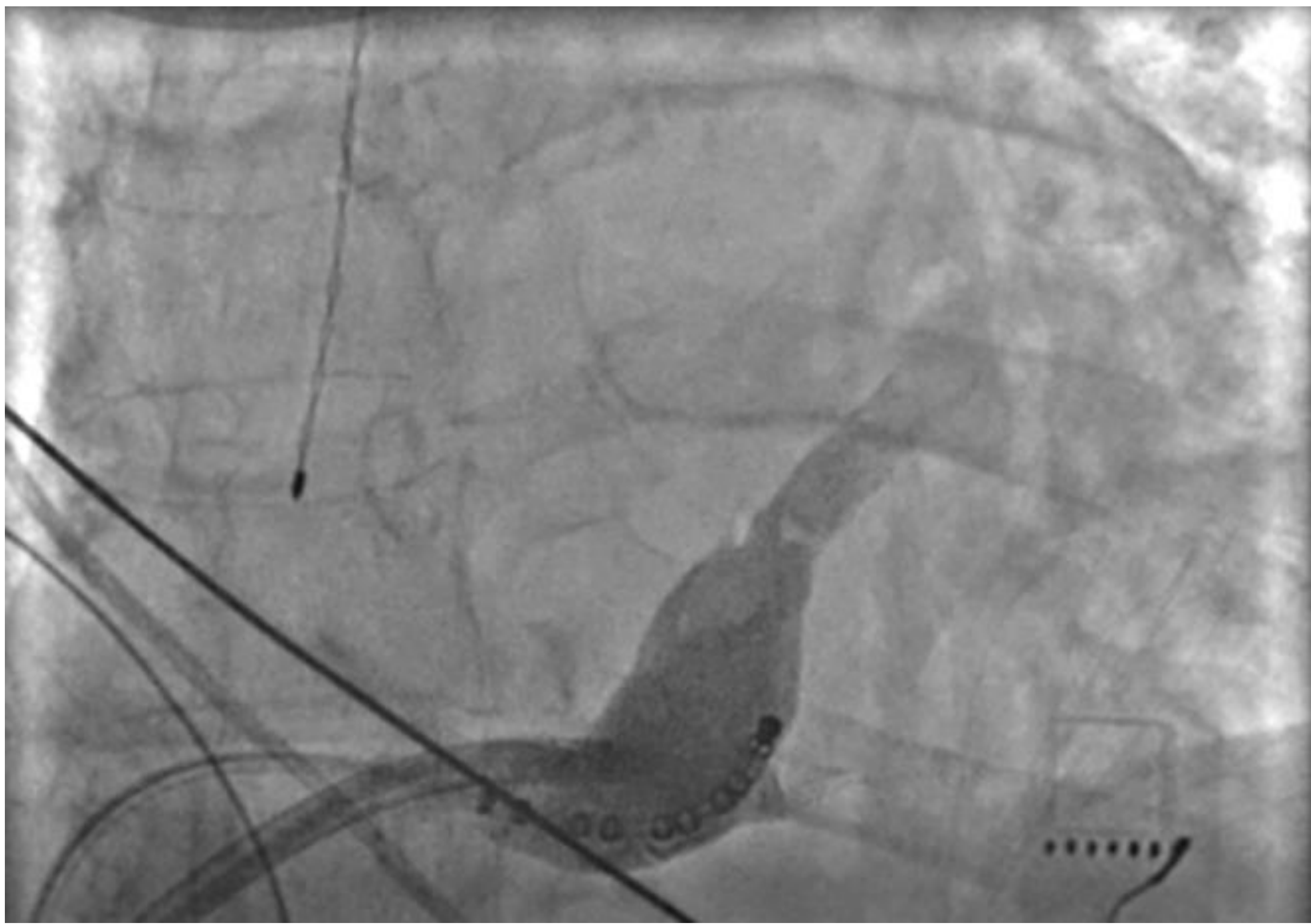

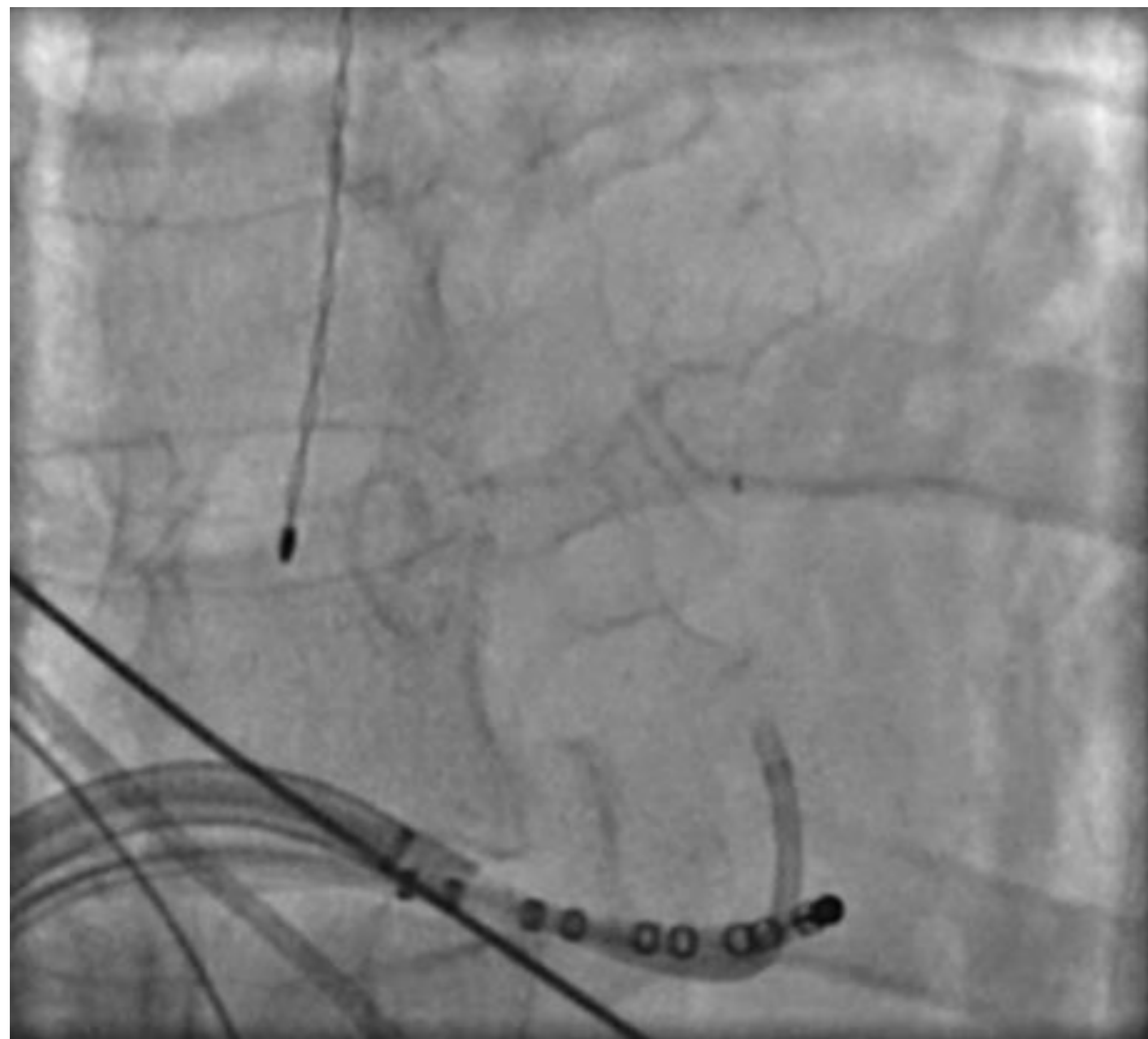

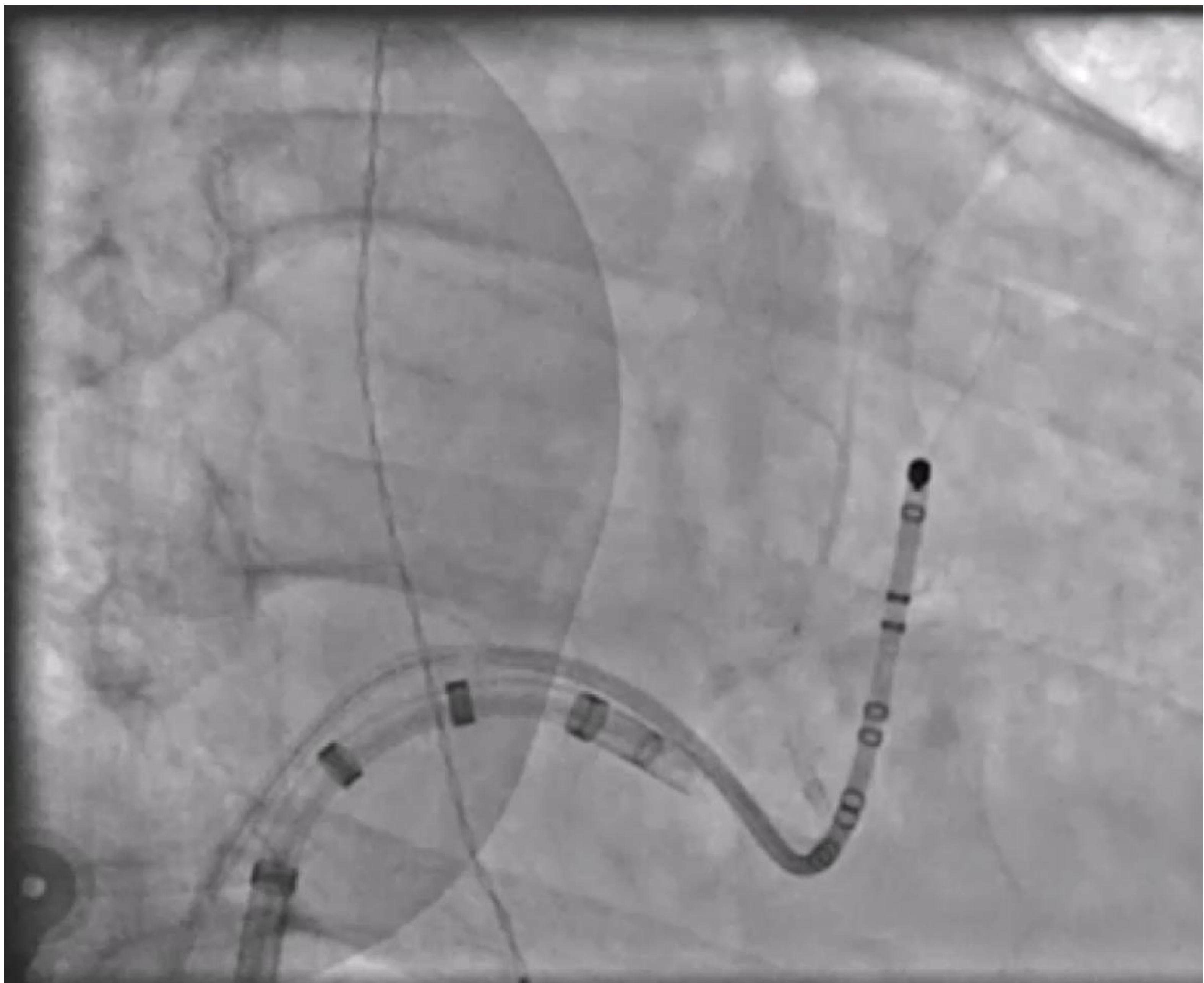

Repérer le Marshall

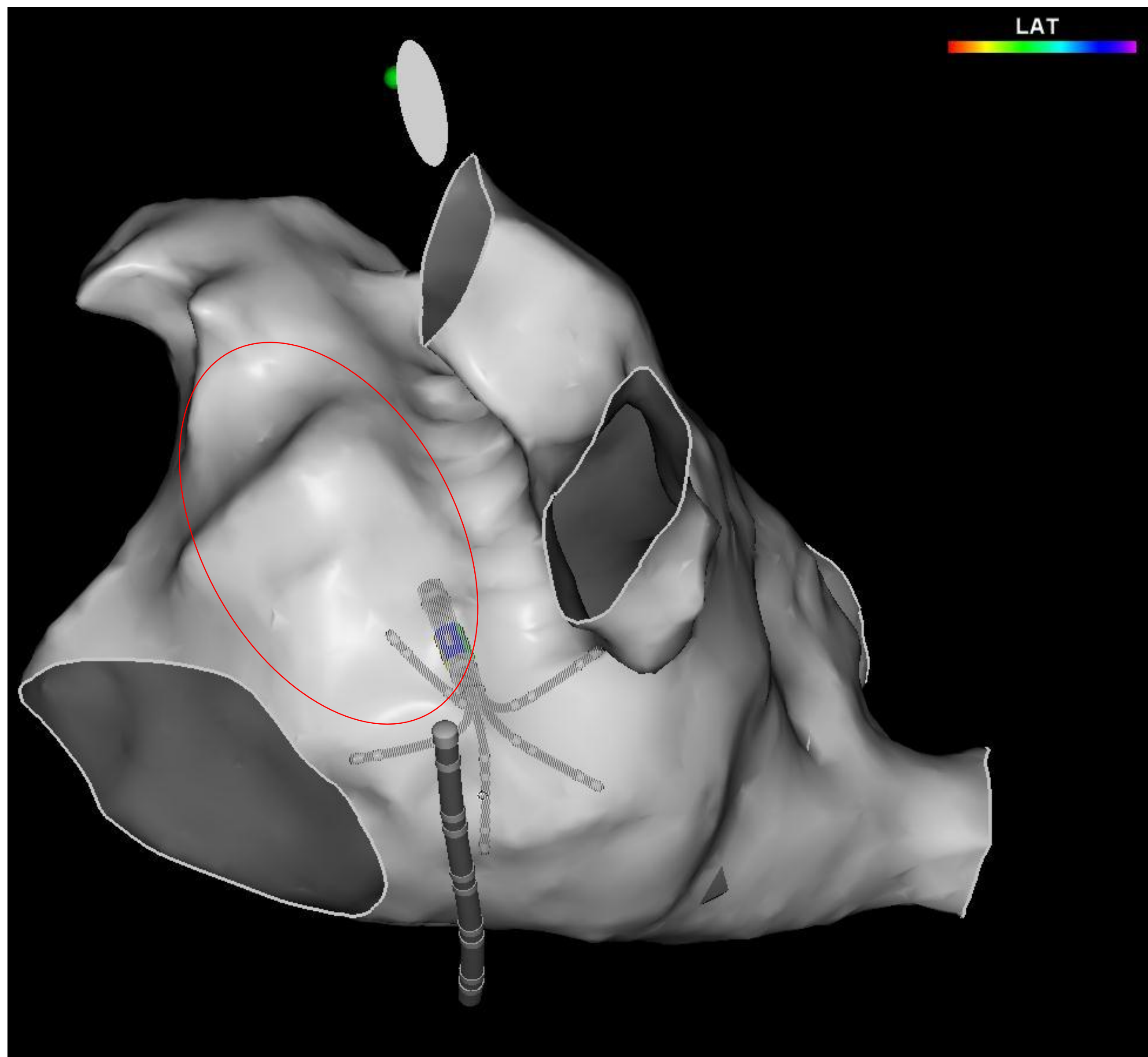

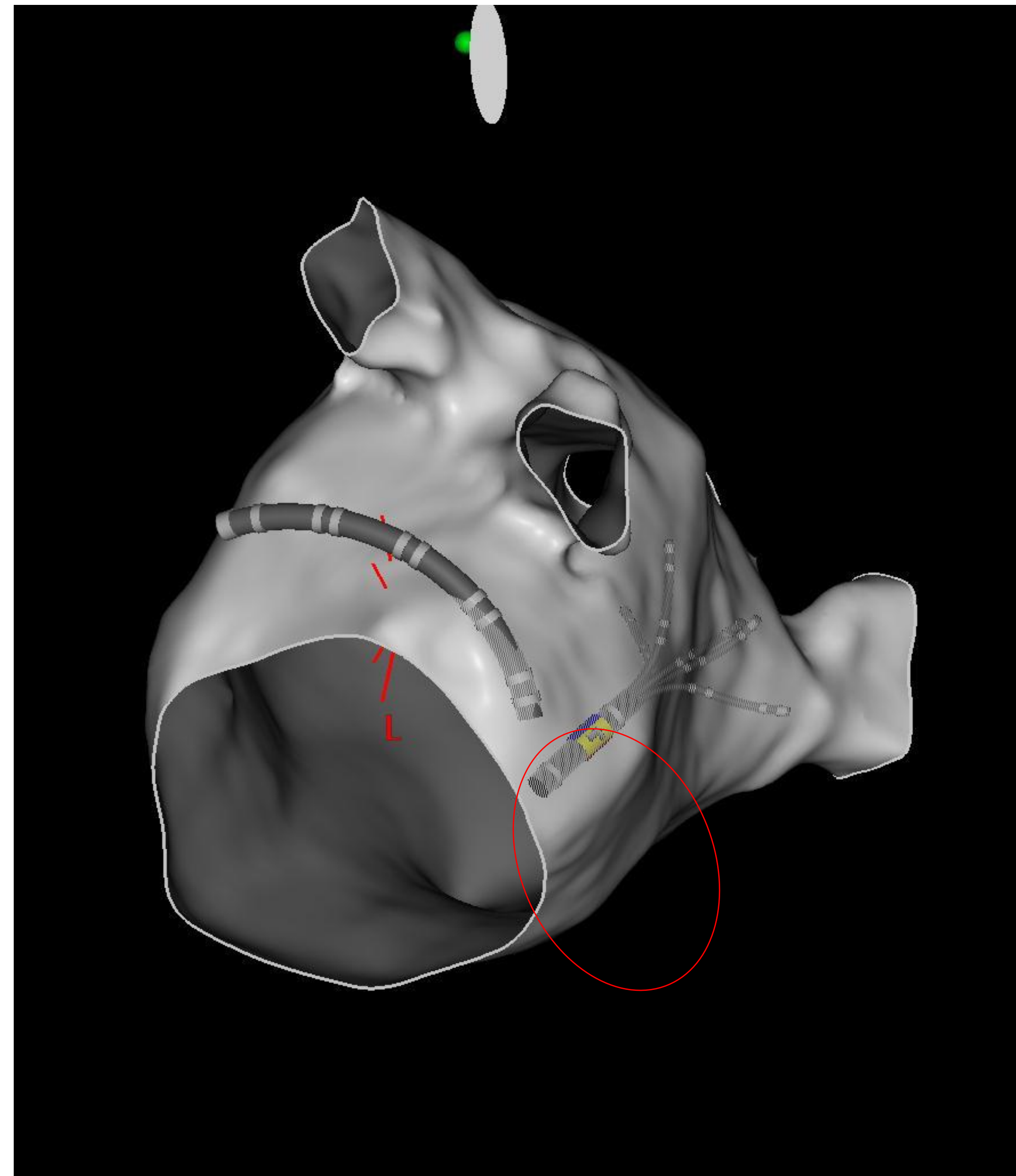

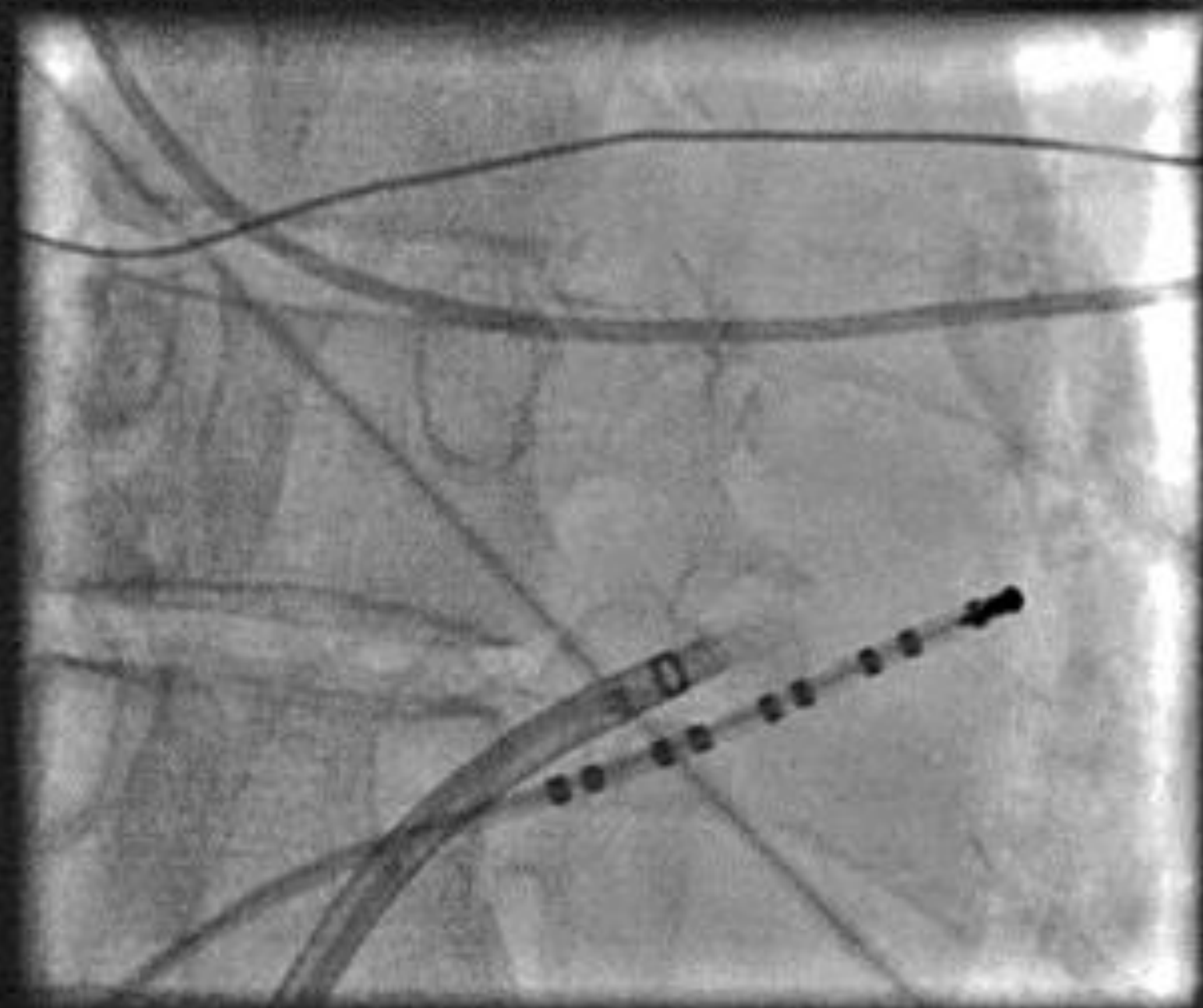

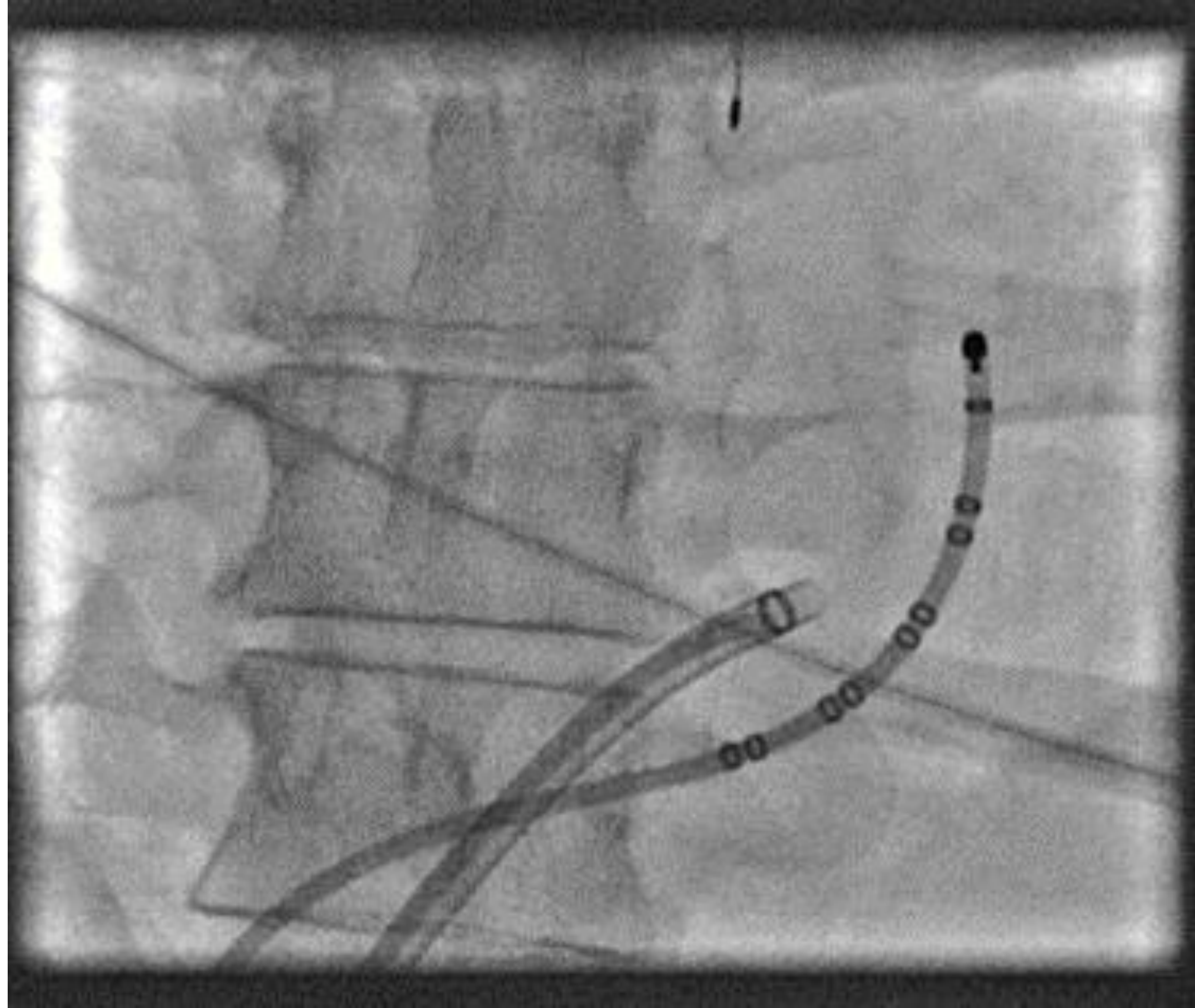

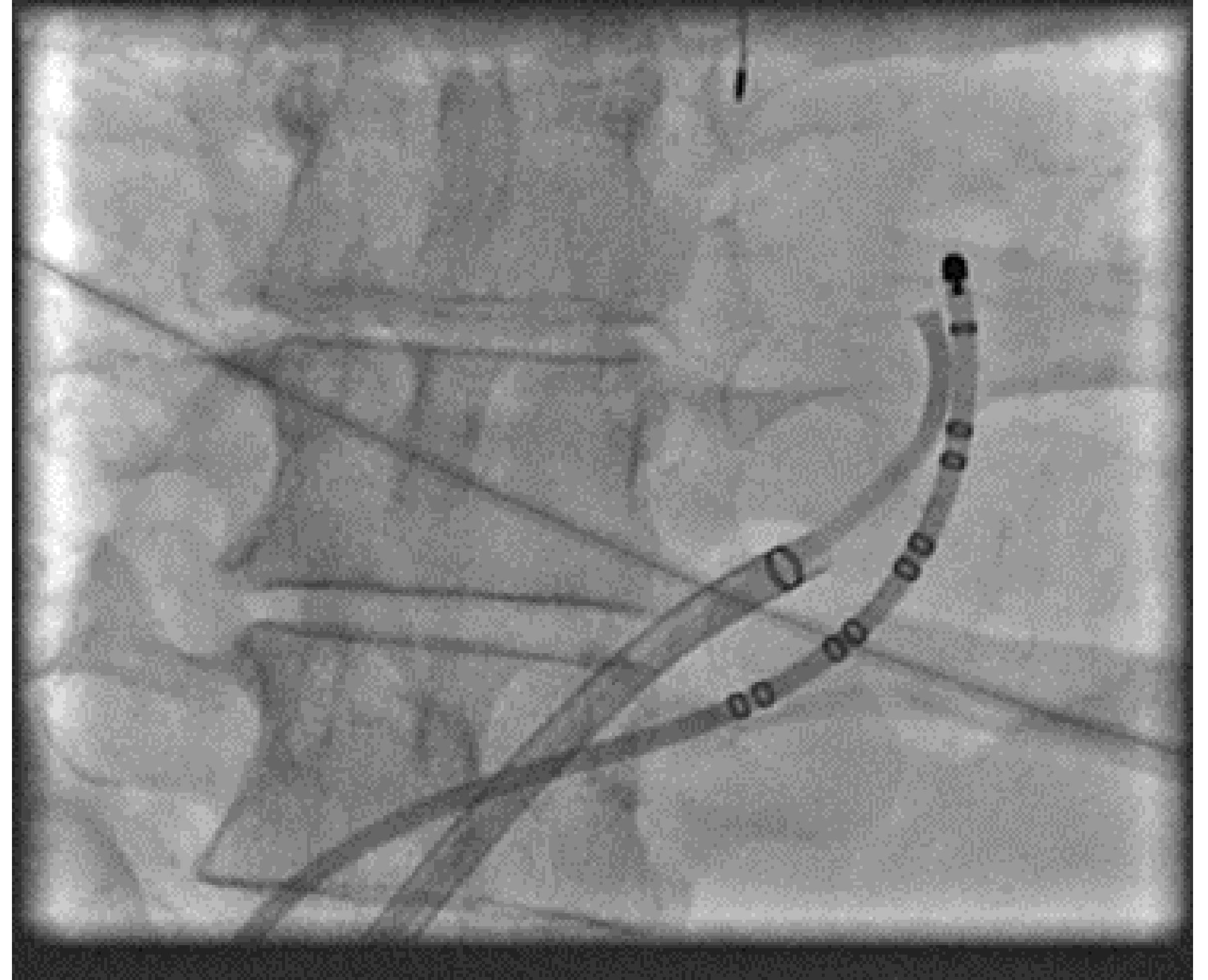

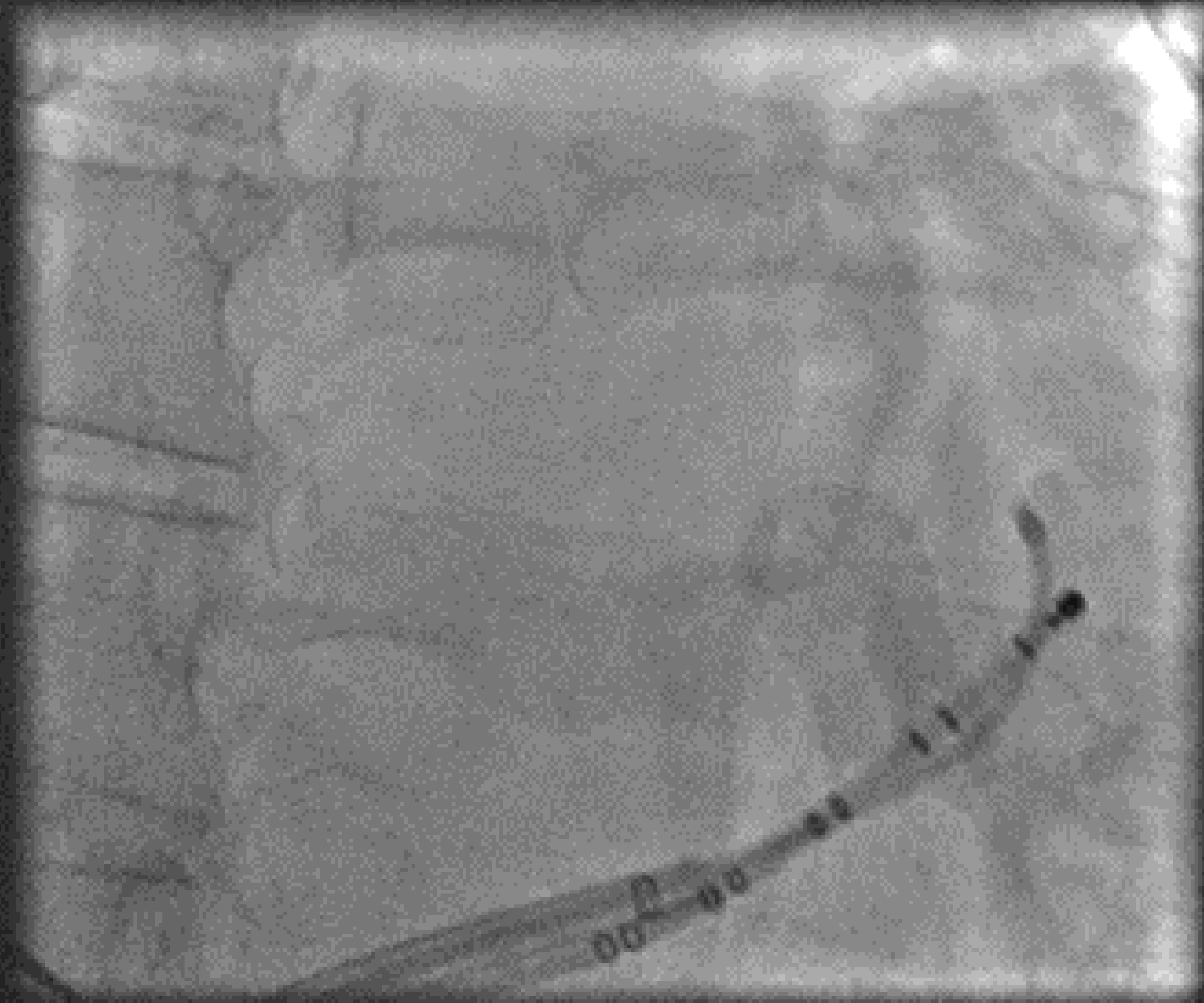

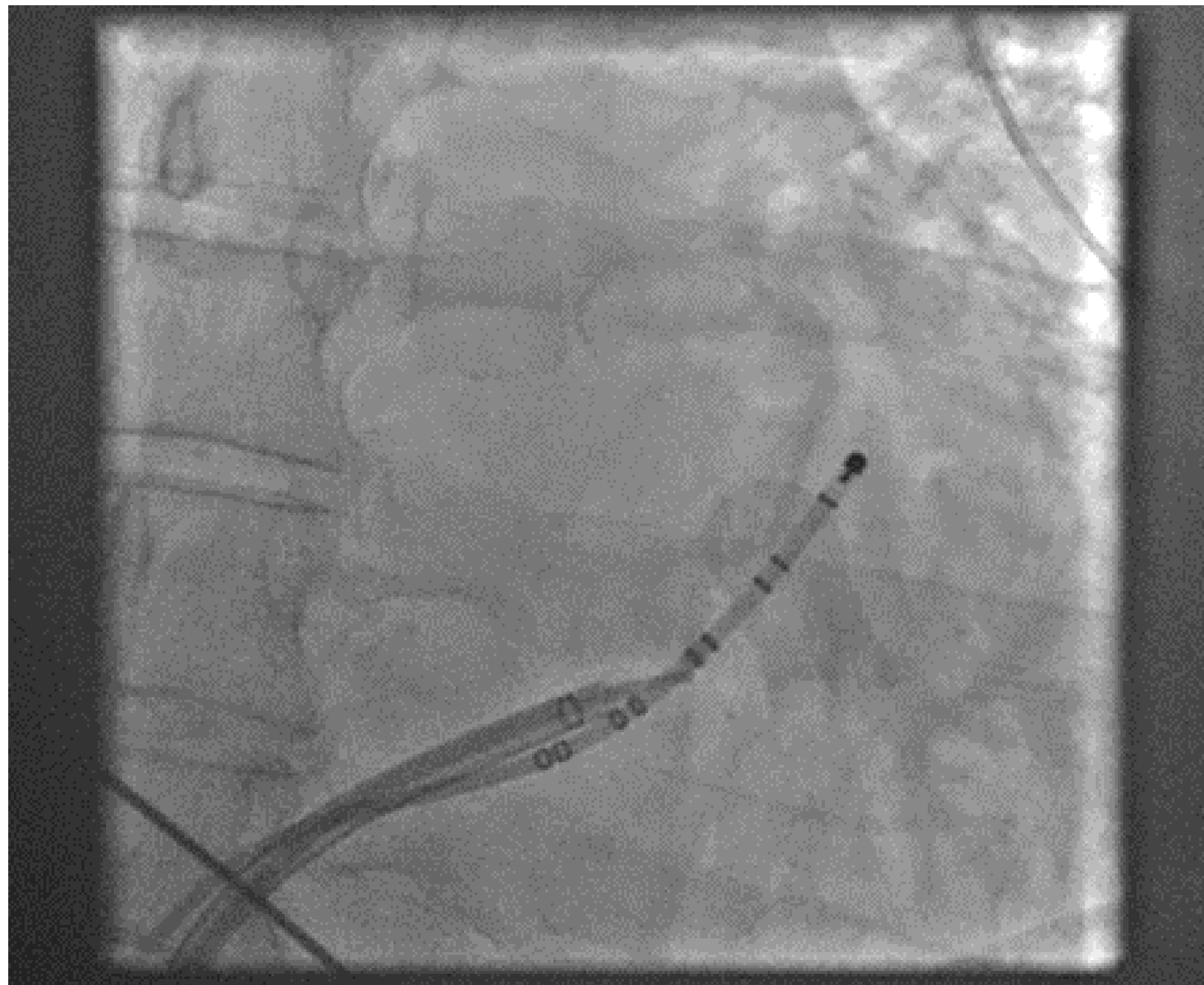

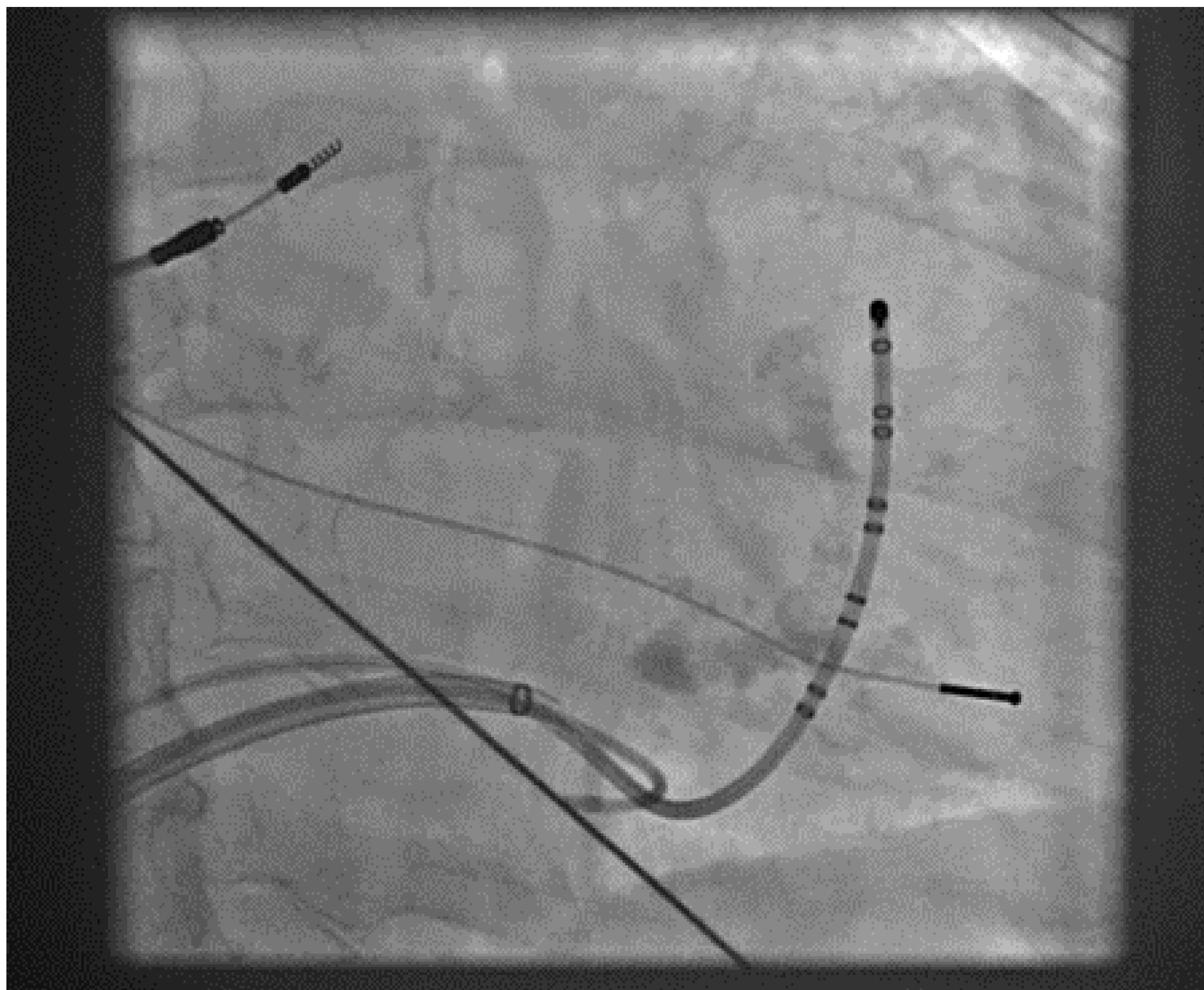

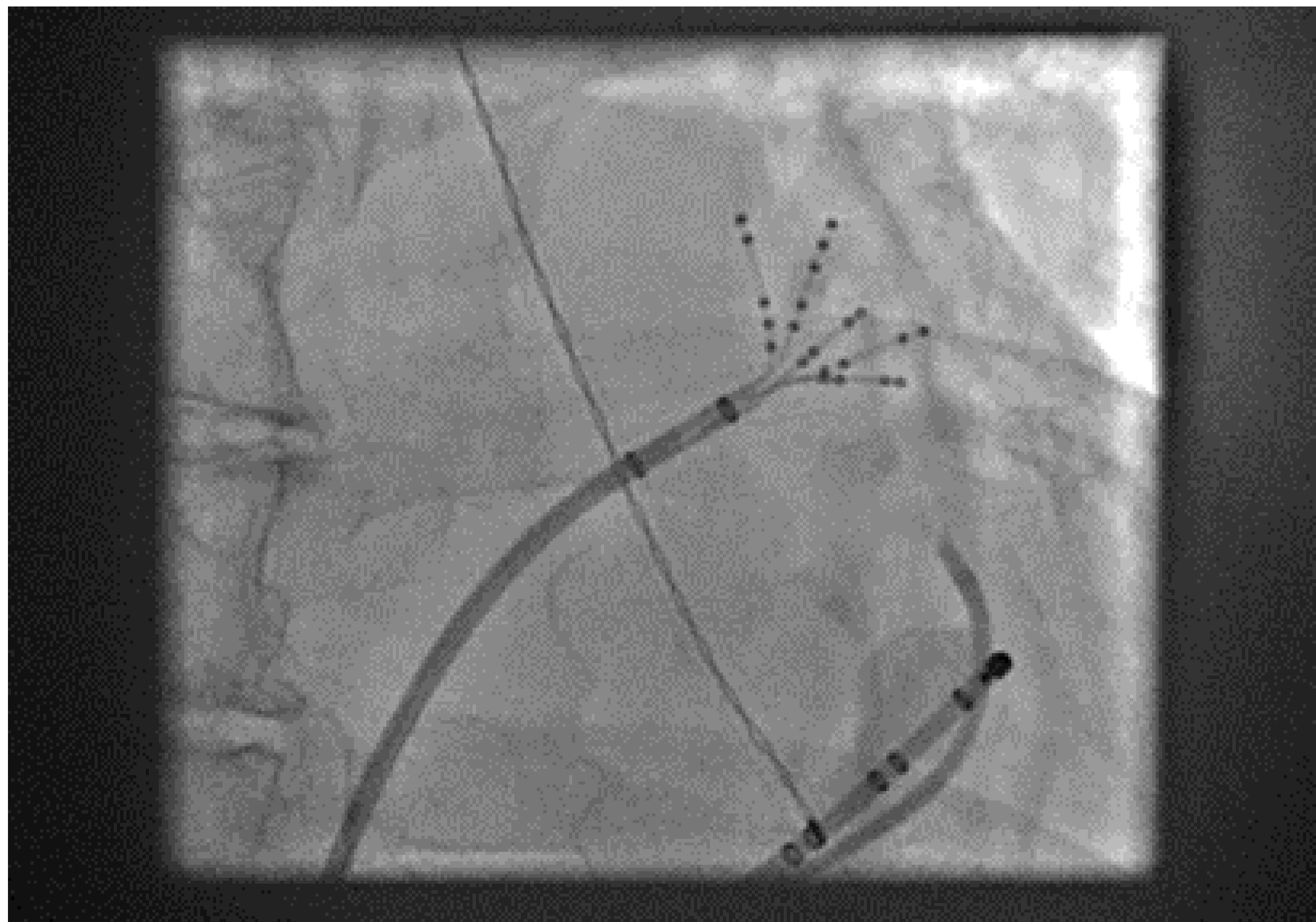

Quelle sonde?

Judkins Left



LCB



Multipurpose



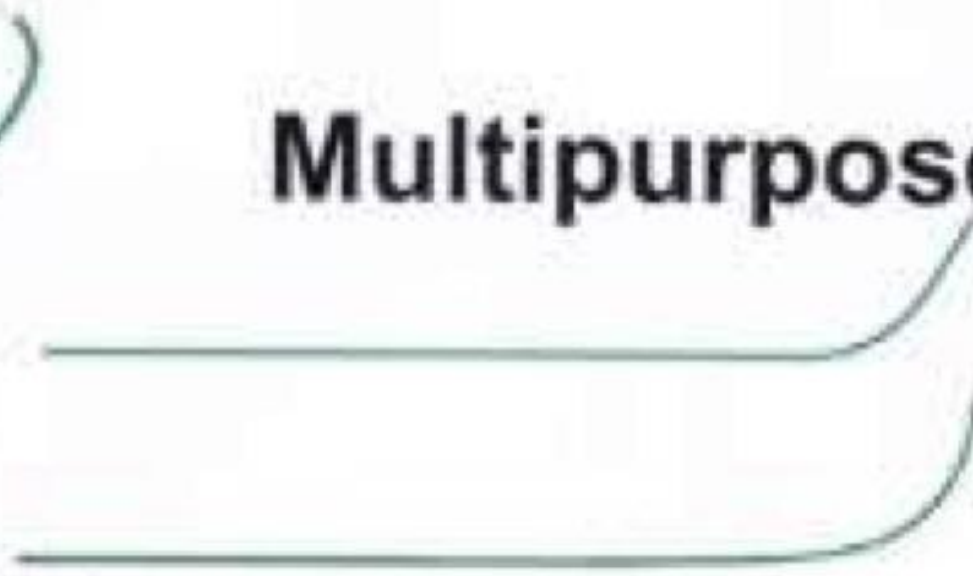

2

Judkins Right



RCB



Pigtails



3

Amplatz Right



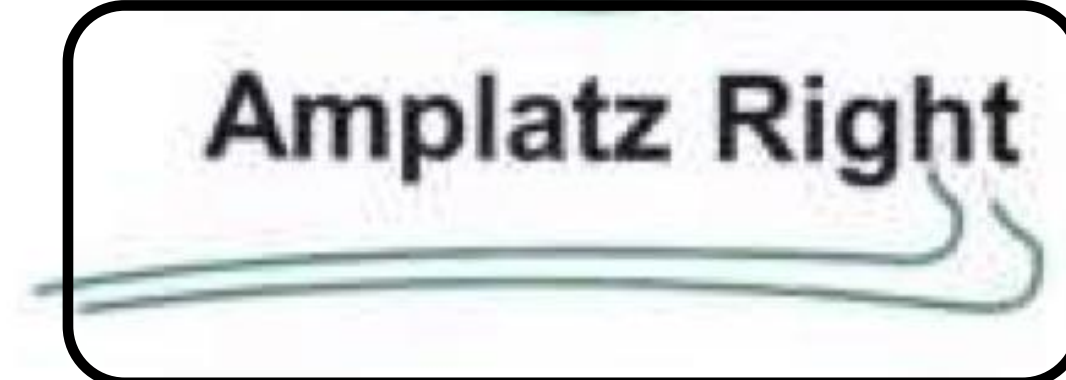

Brachial



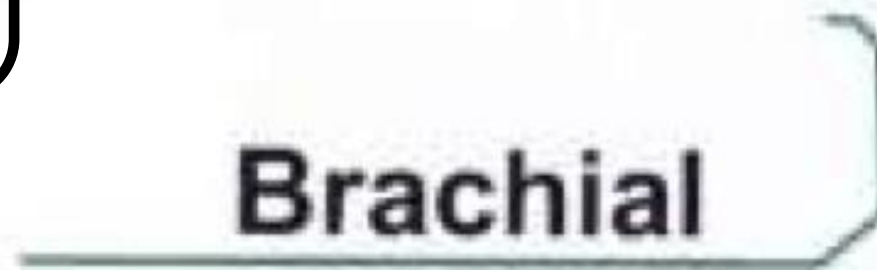

3DRC



Amplatz Left



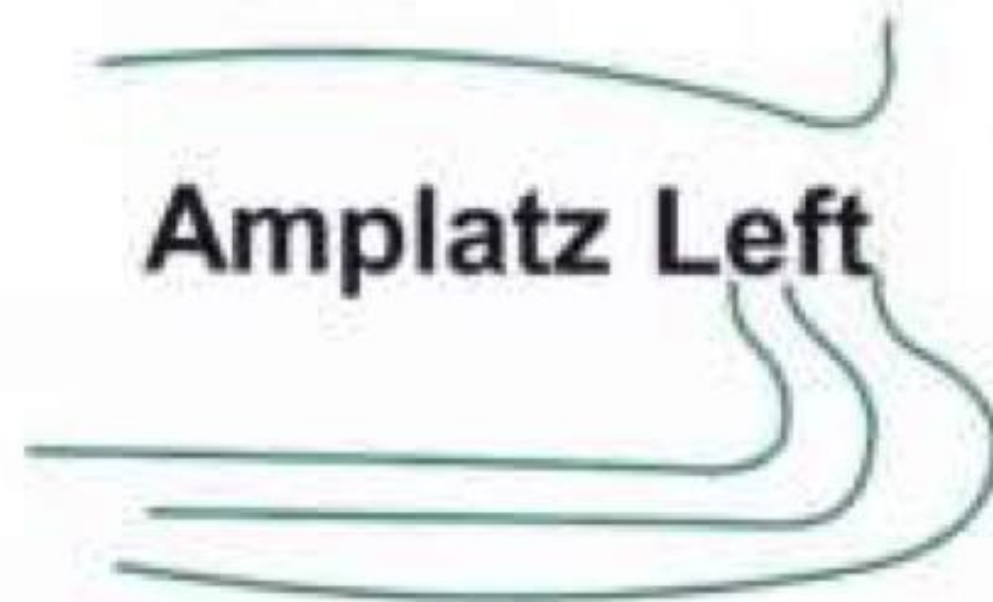

Champ



Sones



NTR

1

IMA

# Cas particuliers

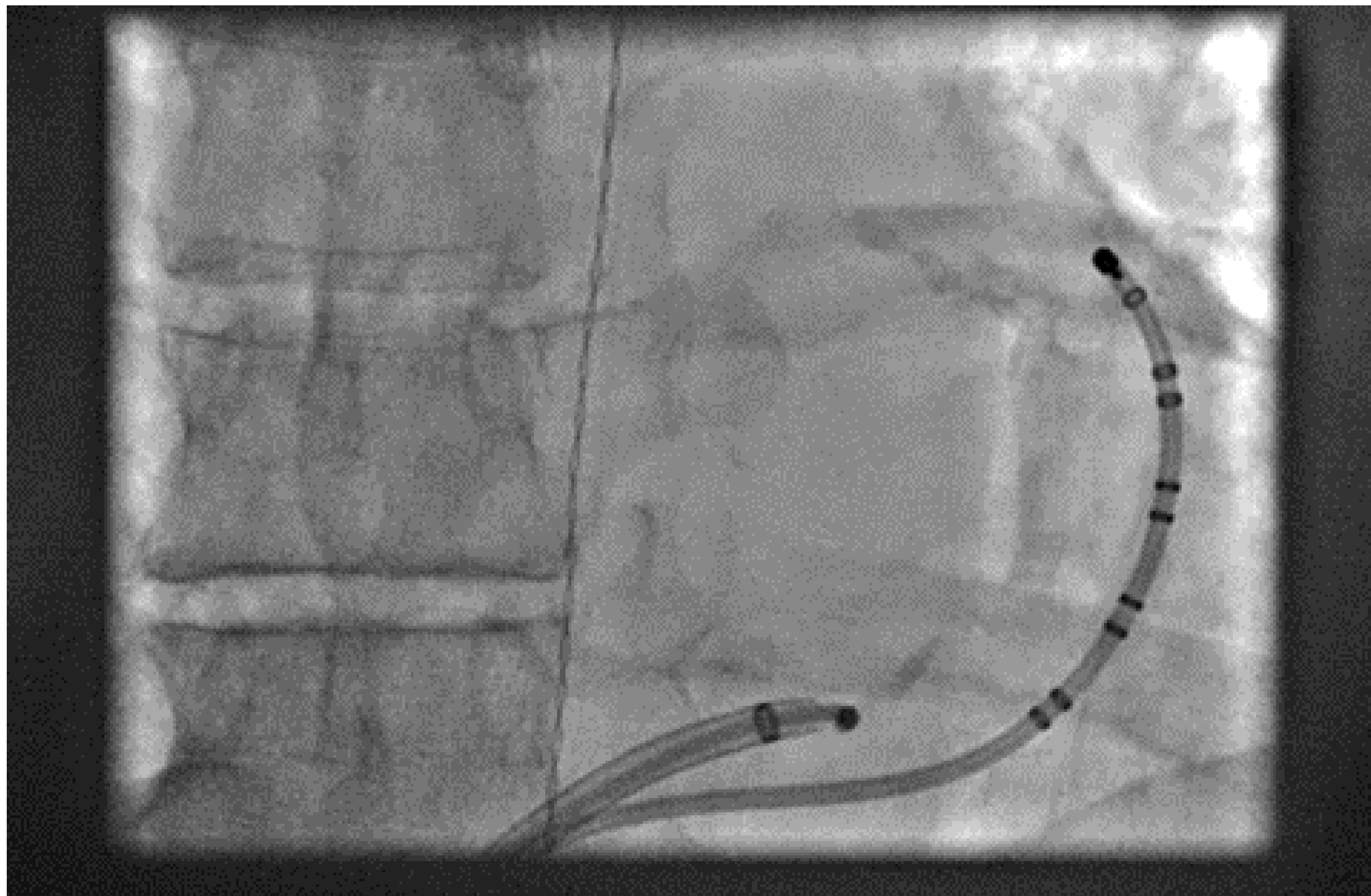

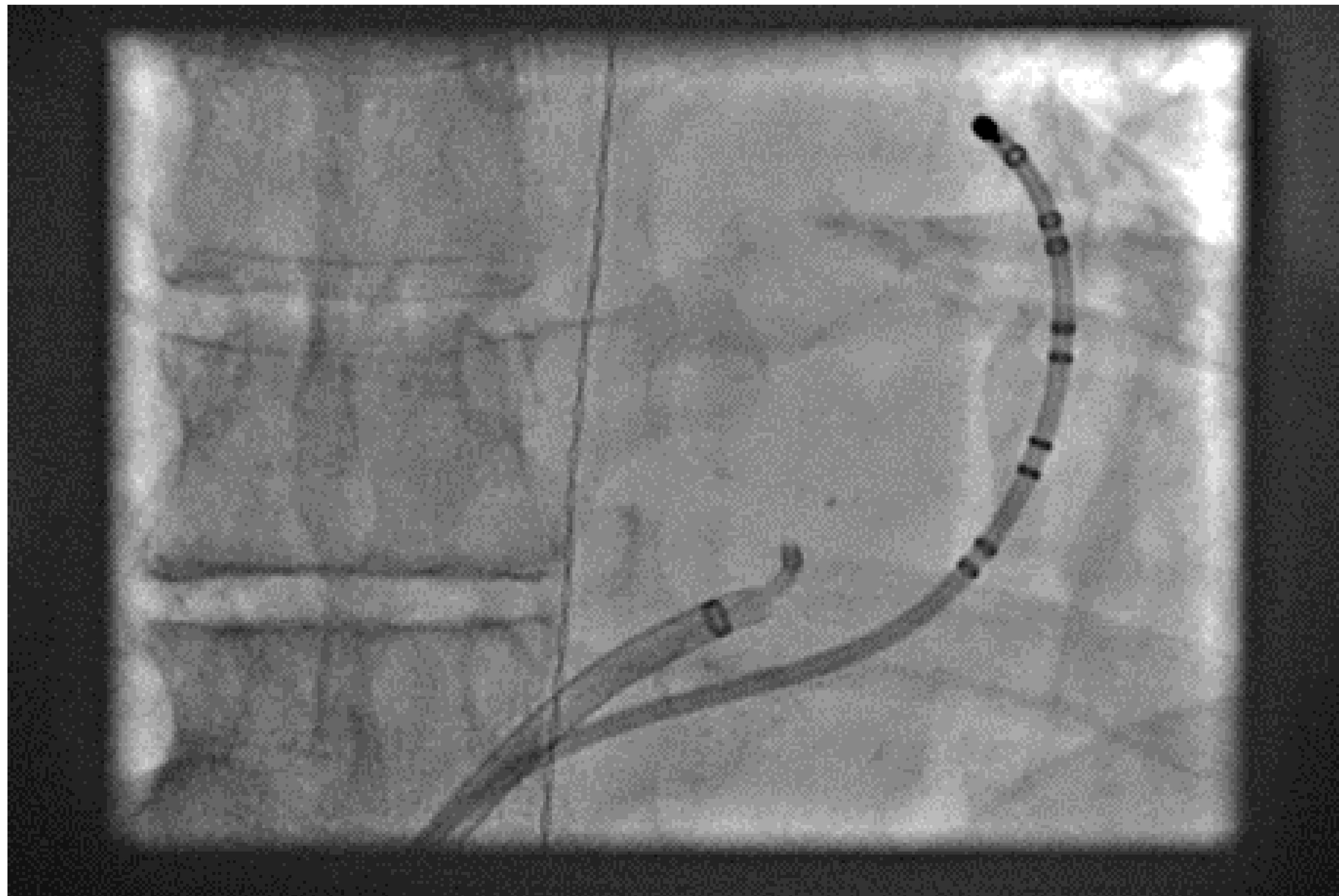

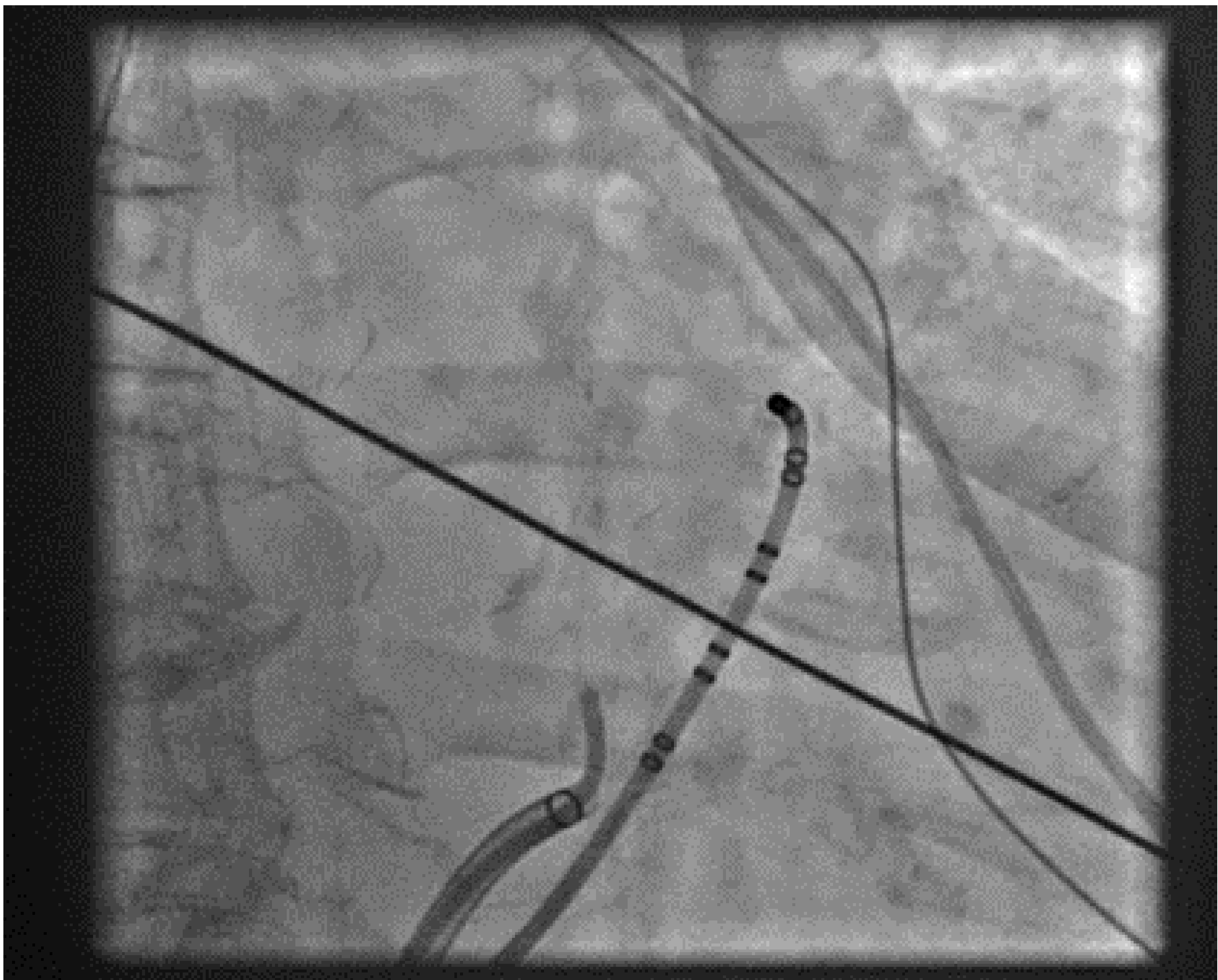

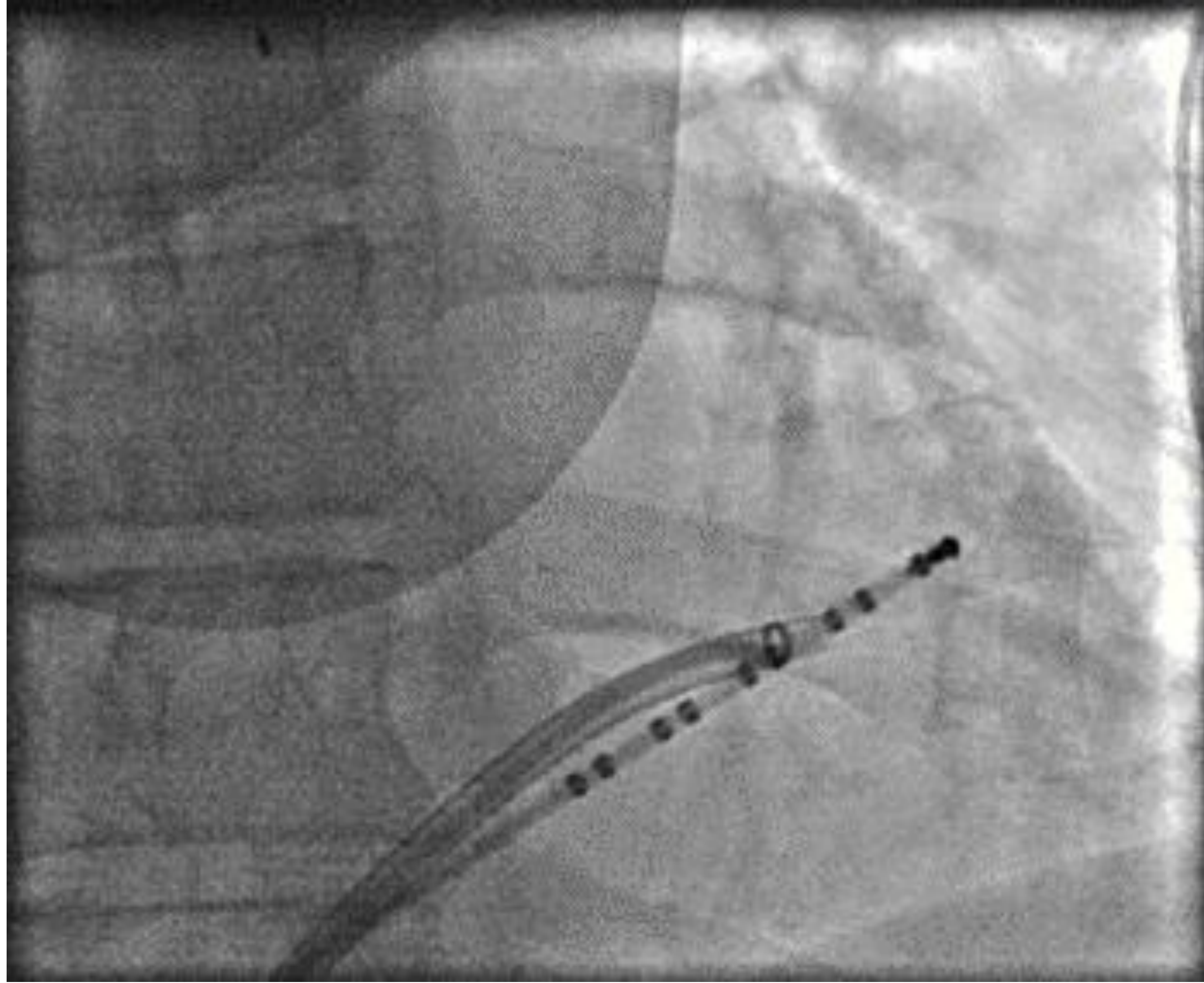

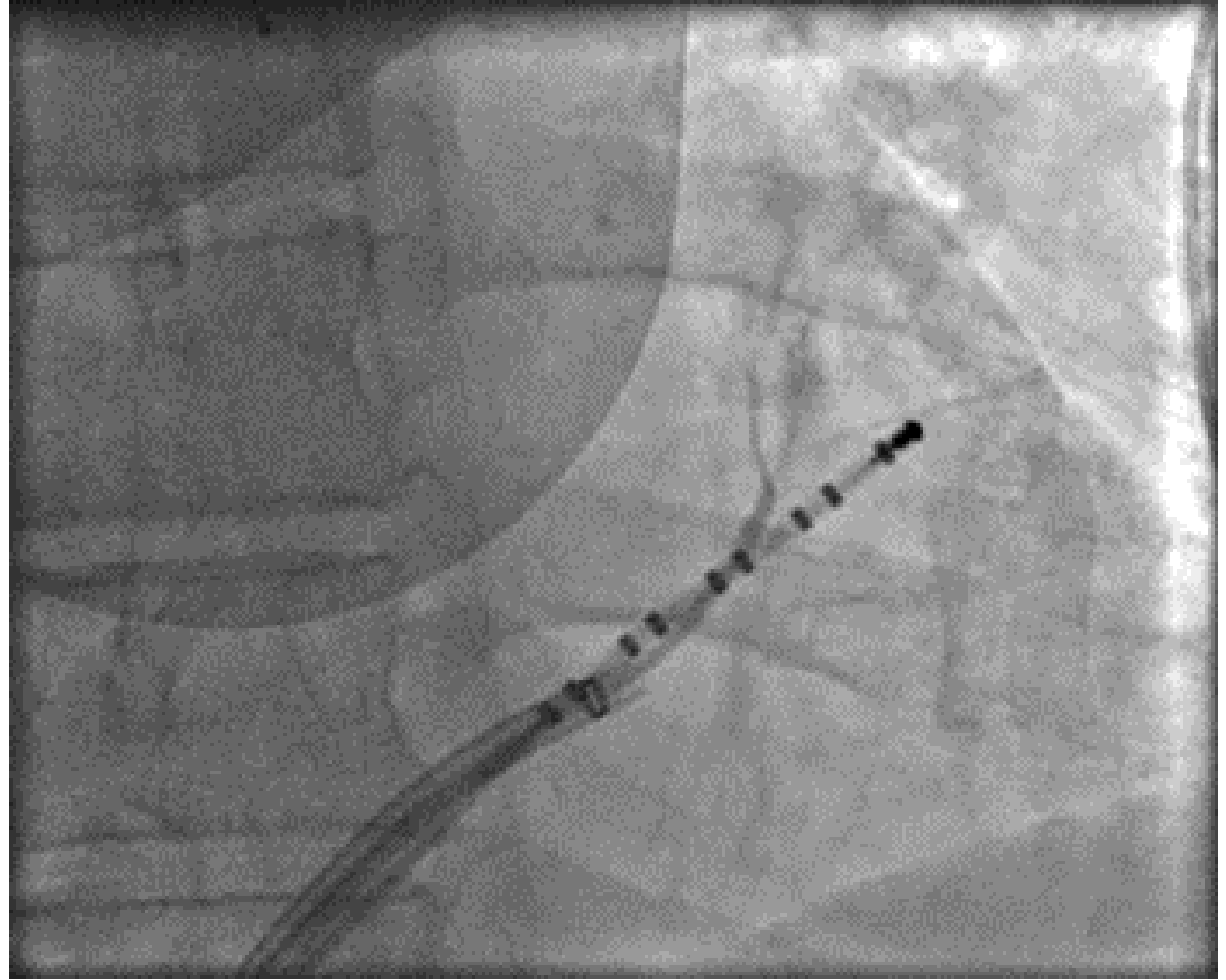

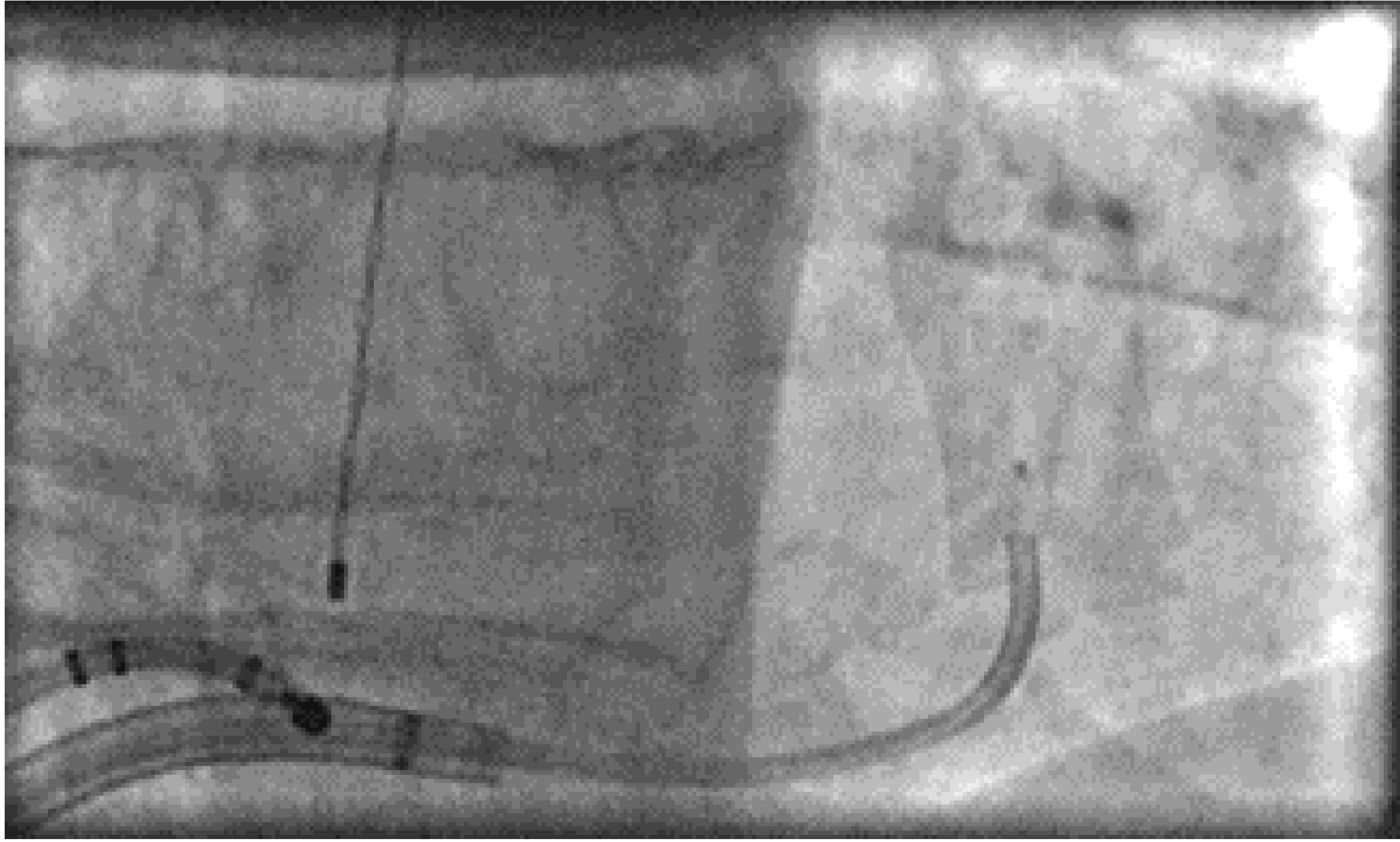

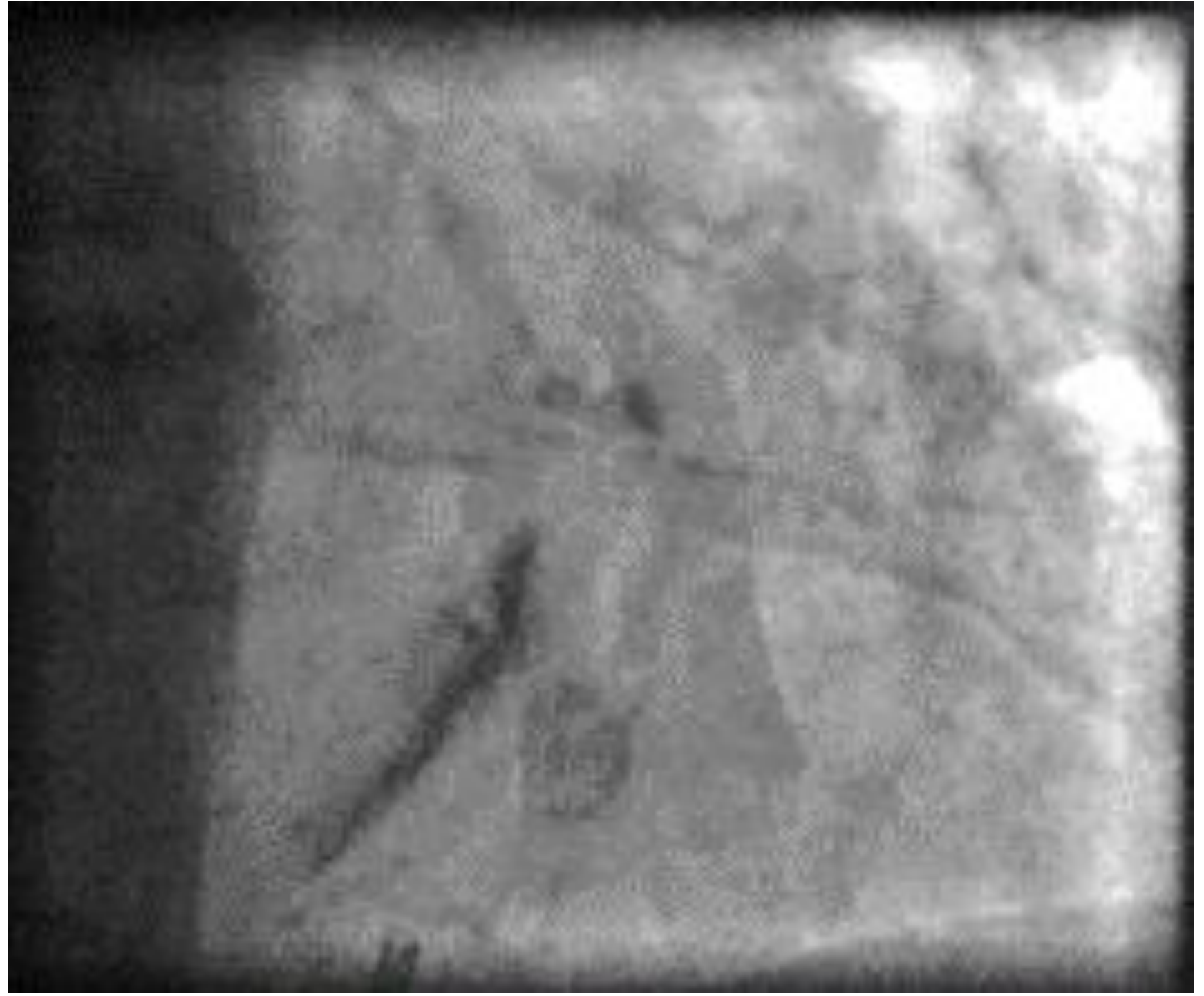

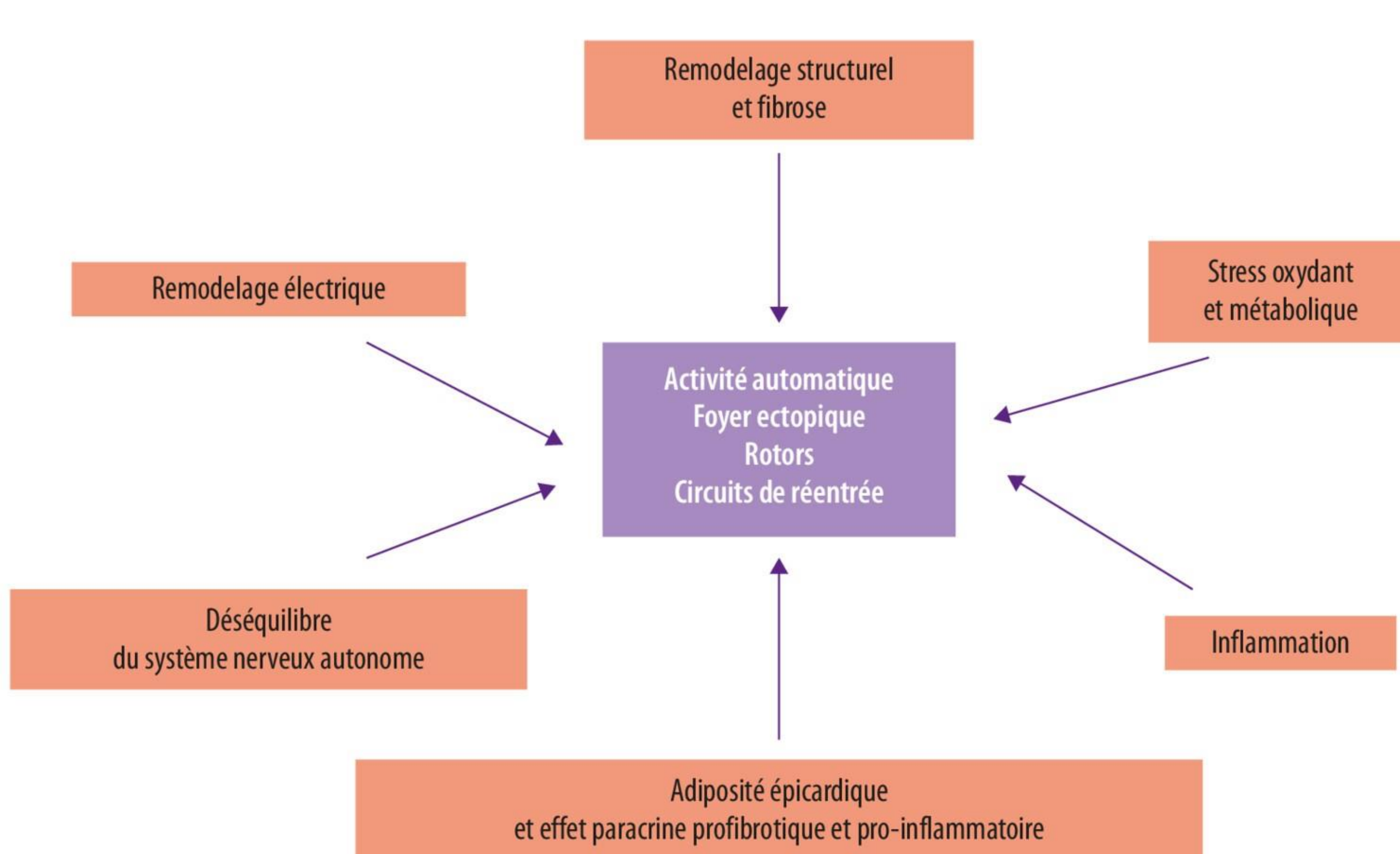

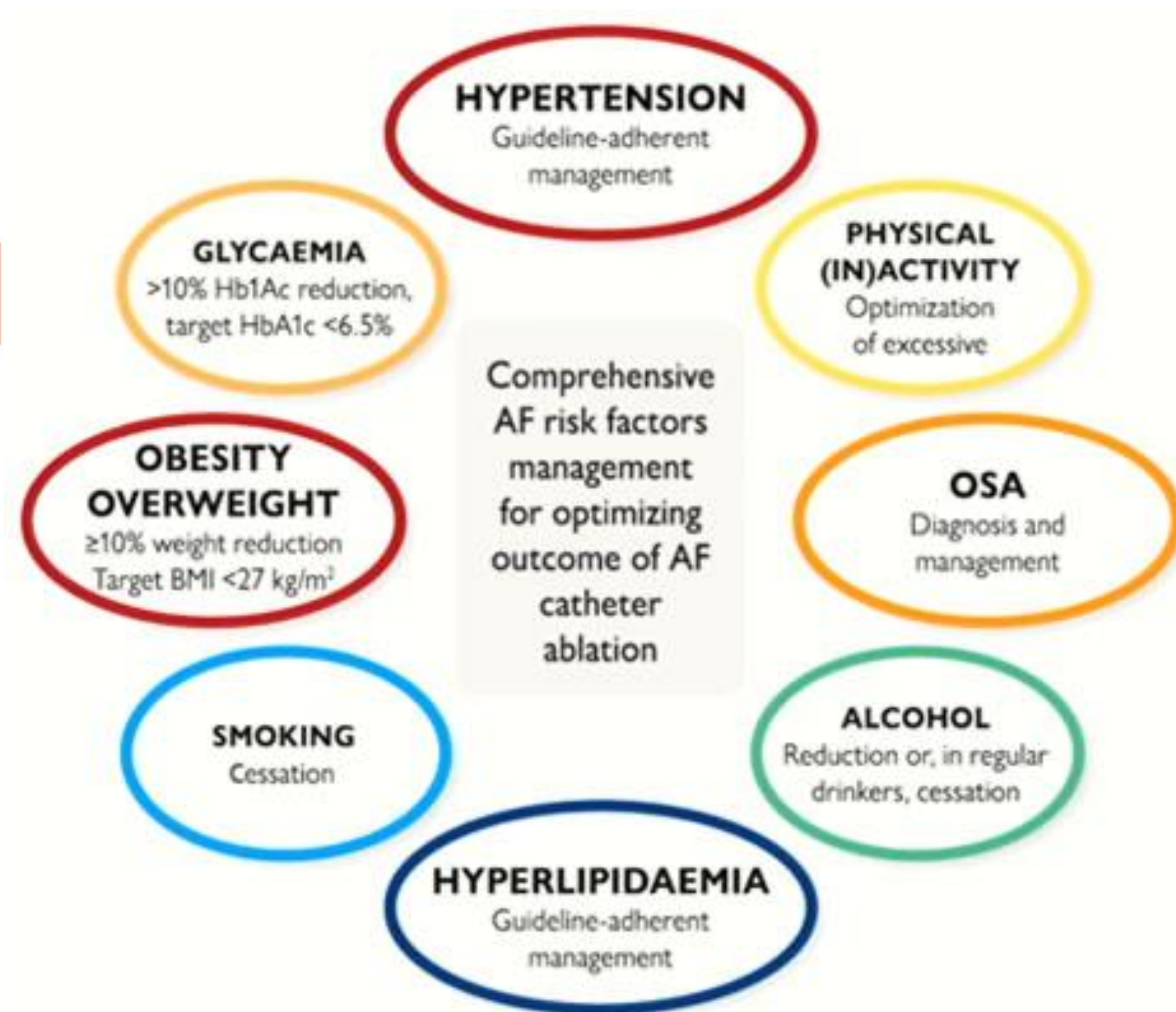

*“Marshall ethanolization, Pulmonary vein isolation and Line completion for  
Ablation of persistent atrial fibrillation”*

MARSHALL-PLAN  
Sponsor code: CHUBX 2019/55

**PV isolation**



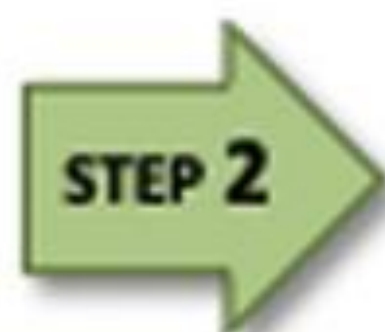

VOM + CS



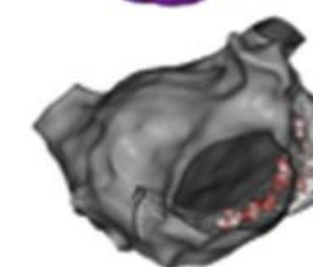

**PV isolation**



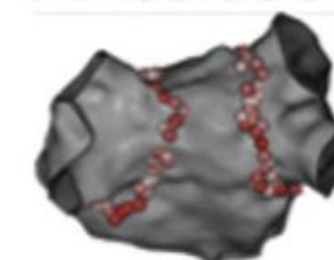

**Lines**





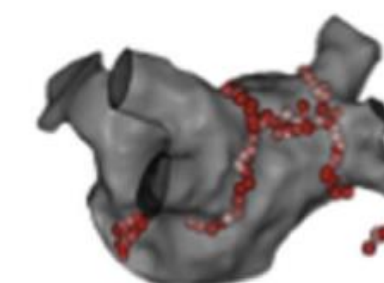

**Merci pour votre attention**